

STEDMAN'S Electronic Medical

Anatomical Images

courtesy of A.D.A.M. Software, Inc.

Dictionary

VERSION 4.0

Images © 1998,
A.D.A.M. Software, Inc.
www.adam.com

- [View Thumbnail Images](#)
- [View Image Titles](#)
- [How to Navigate](#)

Gallery of Images

Click on thumbnail
to view image



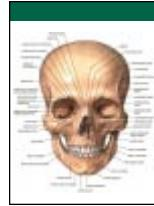

SKULL, ANTERIOR VIEW



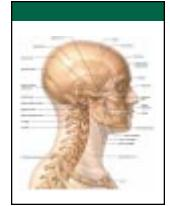

SKELETON OF HEAD AND
NECK, LATERAL VIEW



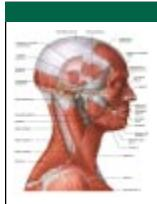

MUSCULATURE OF HEAD AND
NECK, LATERAL VIEW



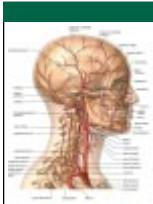

ARTERIES OF HEAD AND
NECK, LATERAL VIEW



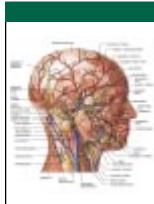

SUPERFICIAL ANATOMY OF
HEAD AND NECK, LATERAL VIEW



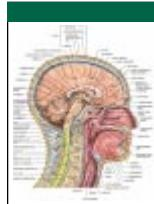

ANATOMY OF HEAD AND
NECK, MIDSAGITTAL VIEW



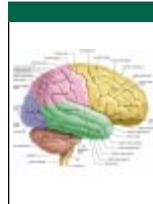

BRAIN, LATERAL VIEW



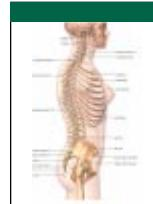

SKELETON, LATERAL VIEW



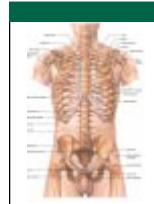

SKELETON, ANTERIOR VIEW



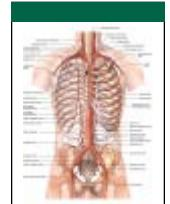

ARTERIES OF THORAX AND
ABDOMEN, ANTERIOR VIEW



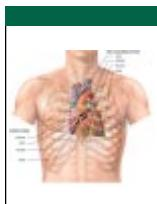

AUSCULTATION POINTS



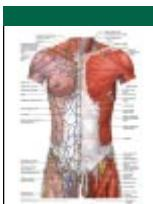

MUSCULATURE OF THORAX
AND ABDOMEN, ANTERIOR
VIEW



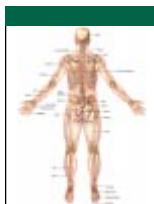

SKELETON, POSTERIOR VIEW



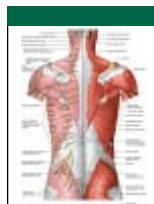

MUSCULATURE OF BACK,
POSTERIOR VIEW



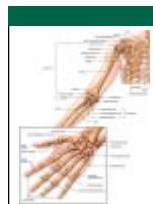

SKELETON OF UPPER LIMB,
ANTERIOR VIEW



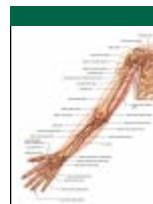

ARTERIES OF UPPER LIMB,
ANTERIOR VIEW



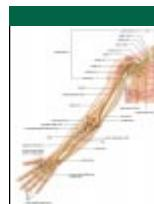

NERVES OF UPPER LIMB,
ANTERIOR VIEW



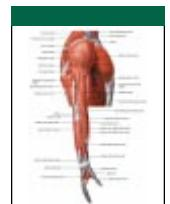

MUSCULATURE OF THORAX
AND UPPER LIMB, LATERAL
VIEW



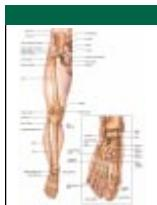

SKELETON OF LOWER LIMB,
ANTERIOR VIEW



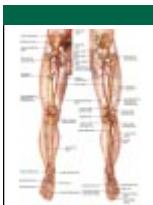

ARTERIES OF LOWER LIMB,
ANTERIOR AND POSTERIOR
VIEWS



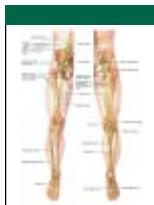

NERVES OF LOWER LIMB,
ANTERIOR AND POSTERIOR
VIEWS



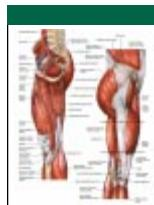

MUSCULATURE OF LOWER
LIMB, LATERAL AND MEDIAL
VIEWS



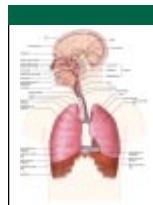

RESPIRATORY SYSTEM,
ANTERIOR VIEW



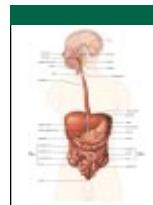

DIGESTIVE SYSTEM,
ANTERIOR VIEW



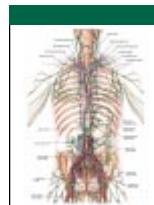

LYMPHATIC SYSTEM,
ANTERIOR VIEW



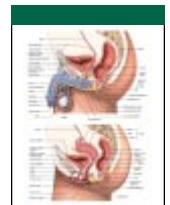

MALE AND FEMALE
UREGONITAL SYSTEMS,
MIDSAGITTAL VIEW

List of Images

Click on image
title to view image

1. SKULL, ANTERIOR VIEW
2. SKELETON OF HEAD AND NECK, LATERAL VIEW
3. MUSCULATURE OF HEAD AND NECK, LATERAL VIEW
4. ARTERIES OF HEAD AND NECK, LATERAL VIEW
5. SUPERFICIAL ANATOMY OF HEAD AND NECK, LATERAL VIEW
6. ANATOMY OF HEAD AND NECK, MIDSAGITTAL VIEW
7. BRAIN, LATERAL VIEW
8. SKELETON, LATERAL VIEW
9. SKELETON, ANTERIOR VIEW
10. ARTERIES OF THORAX AND ABDOMEN, ANTERIOR VIEW
11. AUSCULTATION POINTS
12. MUSCULATURE OF THORAX AND ABDOMEN, ANTERIOR VIEW
13. SKELETON, POSTERIOR VIEW
14. MUSCULATURE OF BACK, POSTERIOR VIEW
15. SKELETON OF UPPER LIMB, ANTERIOR VIEW
16. ARTERIES OF UPPER LIMB, ANTERIOR VIEW
17. NERVES OF UPPER LIMB, ANTERIOR VIEW
18. MUSCULATURE OF THORAX AND UPPER LIMB, LATERAL VIEW
19. SKELETON OF LOWER LIMB, ANTERIOR VIEW
20. ARTERIES OF LOWER LIMB, ANTERIOR AND POSTERIOR VIEWS
21. NERVES OF LOWER LIMB, ANTERIOR AND POSTERIOR VIEWS
22. MUSCULATURE OF LOWER LIMB, LATERAL AND MEDIAL VIEWS
23. RESPIRATORY SYSTEM, ANTERIOR VIEW
24. DIGESTIVE SYSTEM, ANTERIOR VIEW
25. LYMPHATIC SYSTEM, ANTERIOR VIEW
26. MALE AND FEMALE UROGENITAL SYSTEMS, MIDSAGITTAL VIEW

Plate 1: SKULL, ANTERIOR VIEW

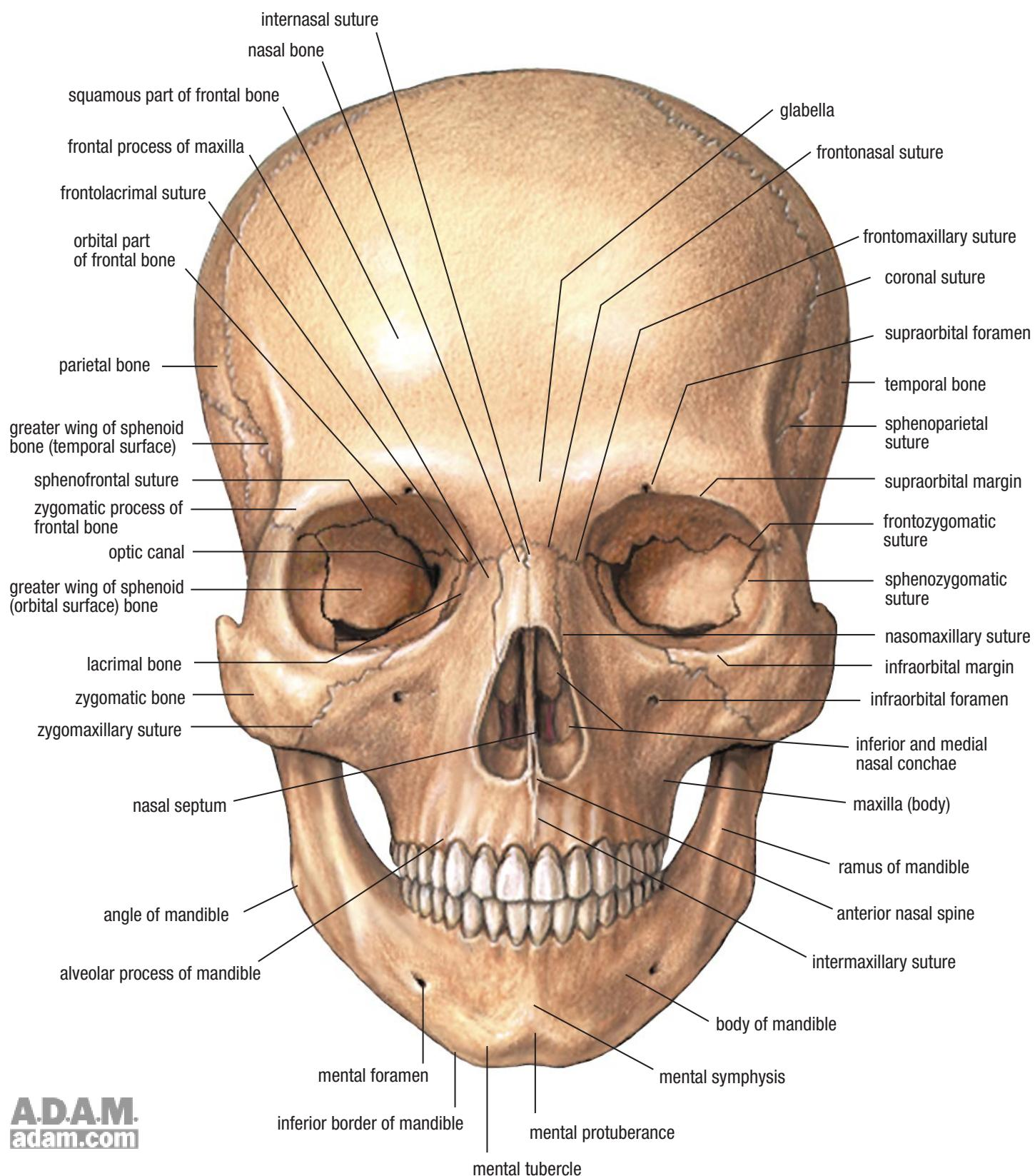

Plate 2: SKELETON OF HEAD AND NECK, LATERAL VIEW

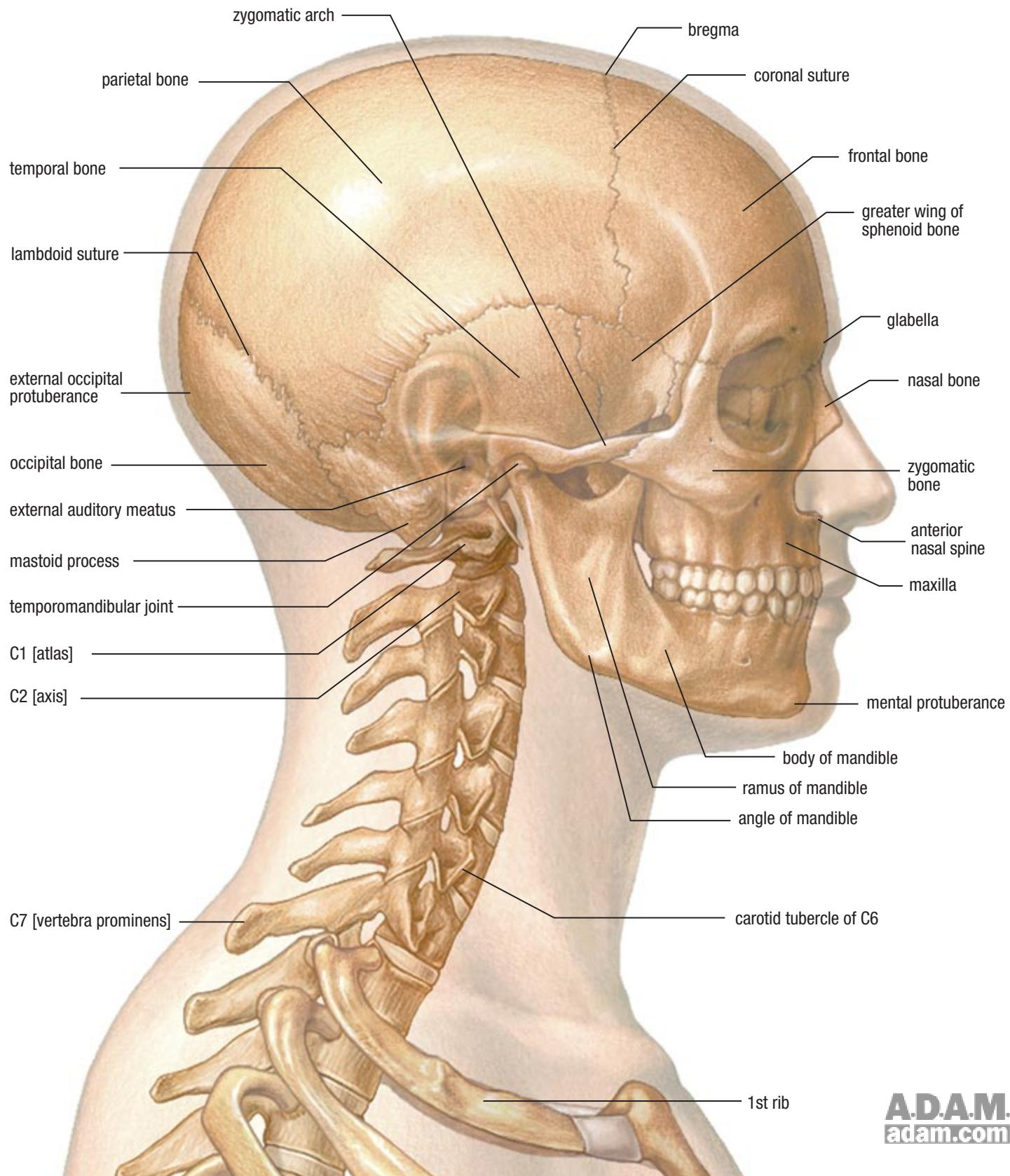

Plate 3: MUSCULATURE OF HEAD AND NECK, LATERAL VIEW



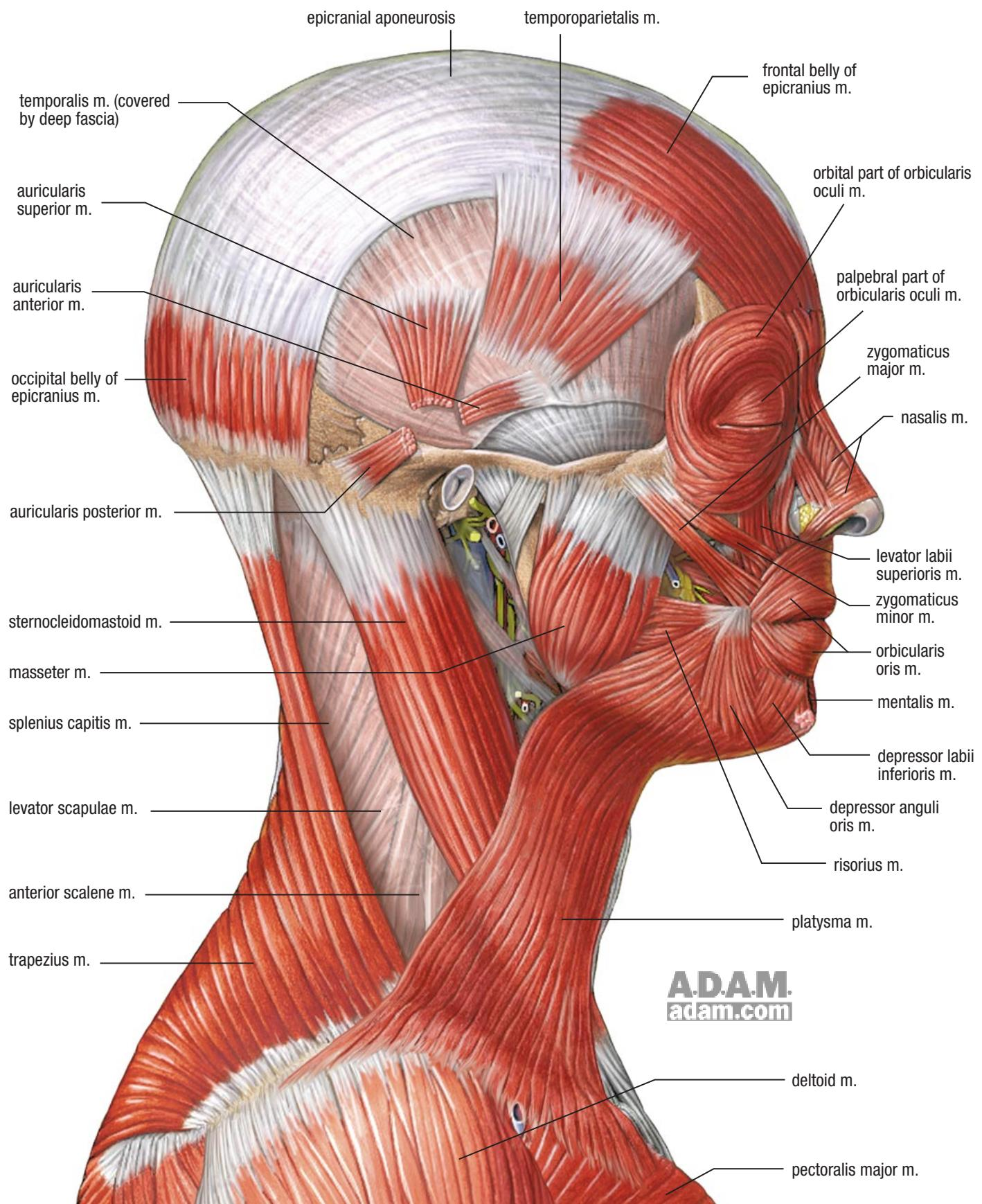

A.D.A.M.
adam.com

Plate 4: ARTERIES OF HEAD AND NECK, LATERAL VIEW

ADAM.
adam.com

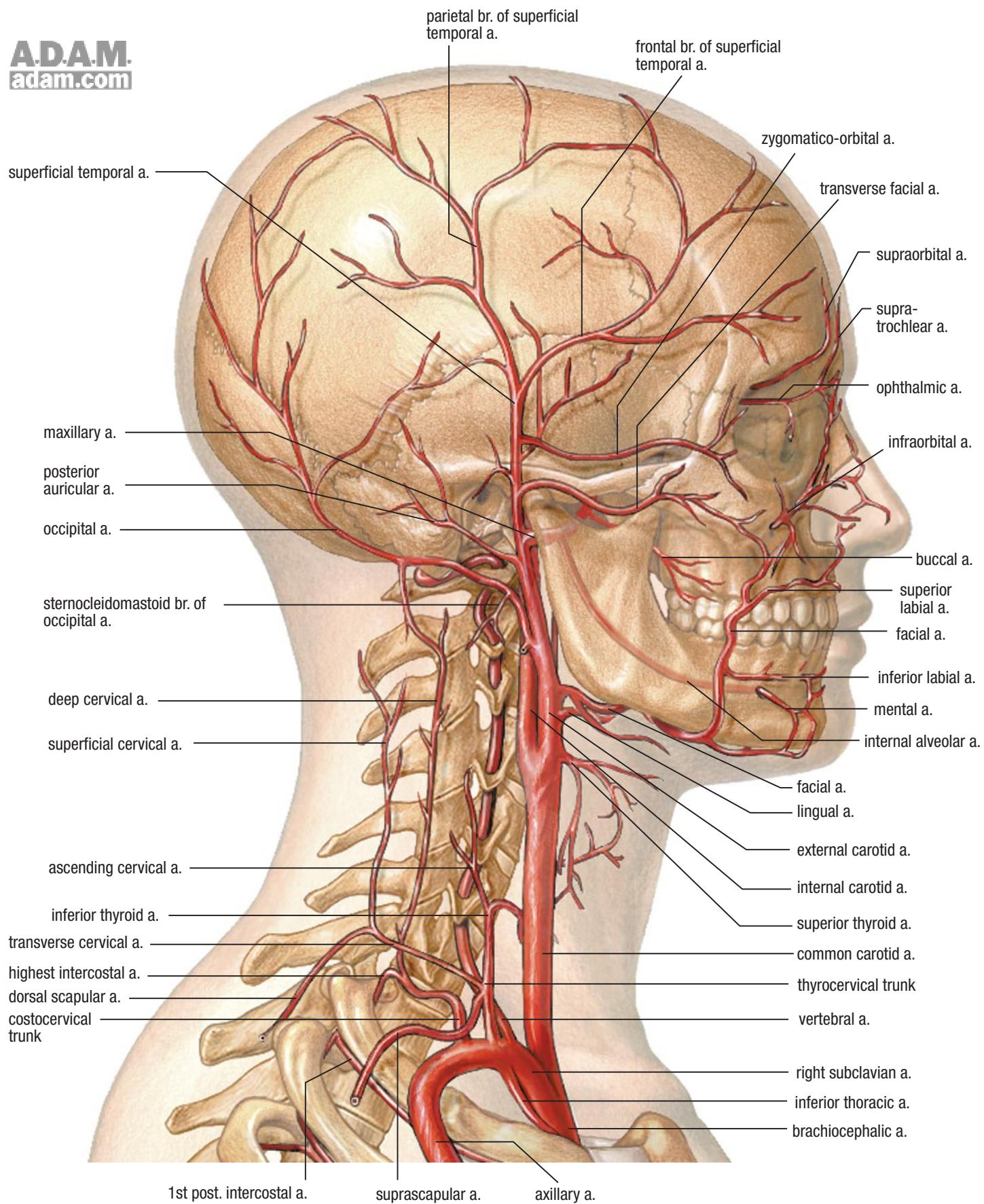

Plate 5: SUPERFICIAL ANATOMY OF HEAD AND NECK, LATERAL VIEW

A.D.A.M.
adam.com

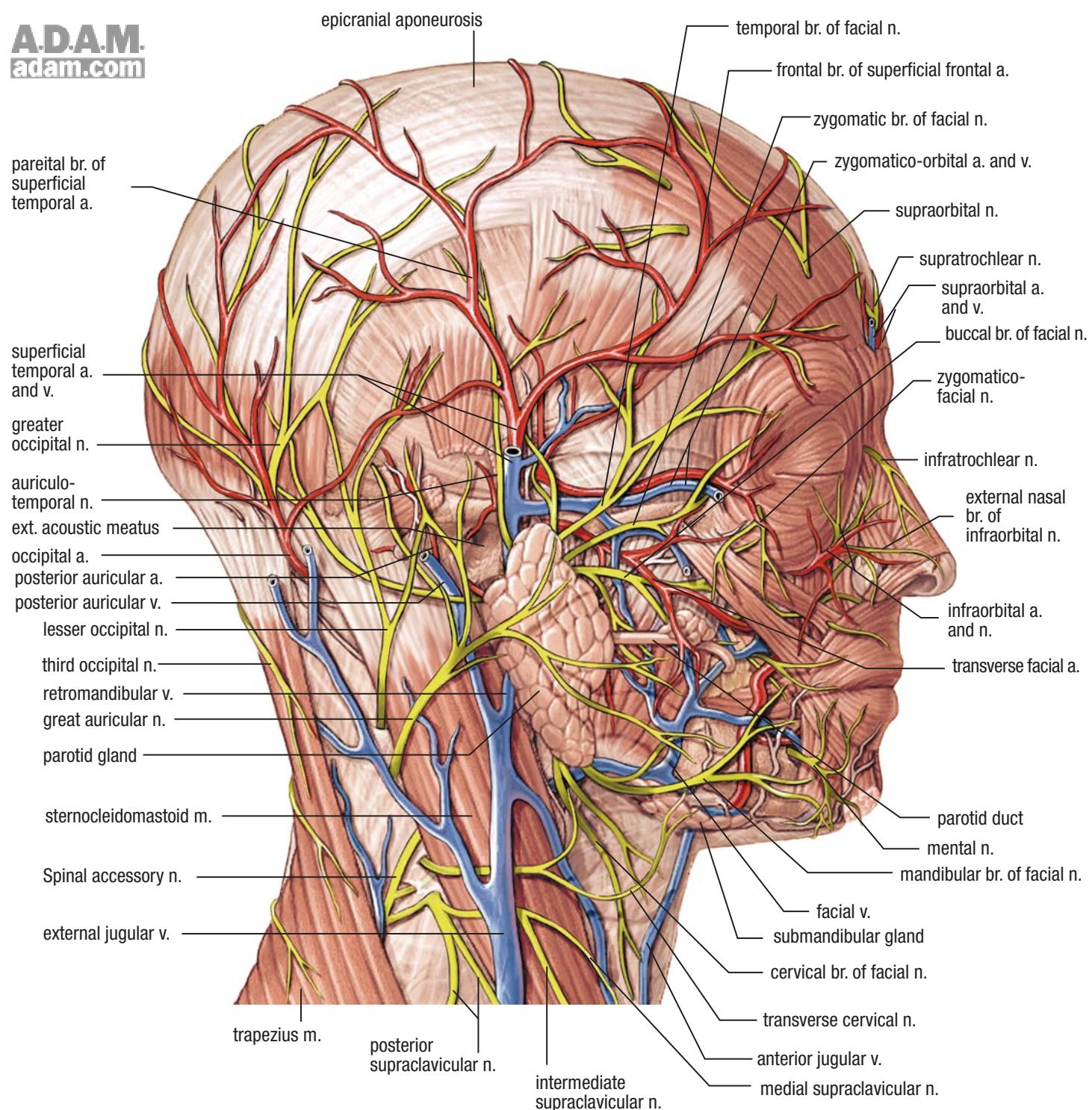

Plate 6: ANATOMY OF HEAD AND NECK, MIDSAGITTAL VIEW

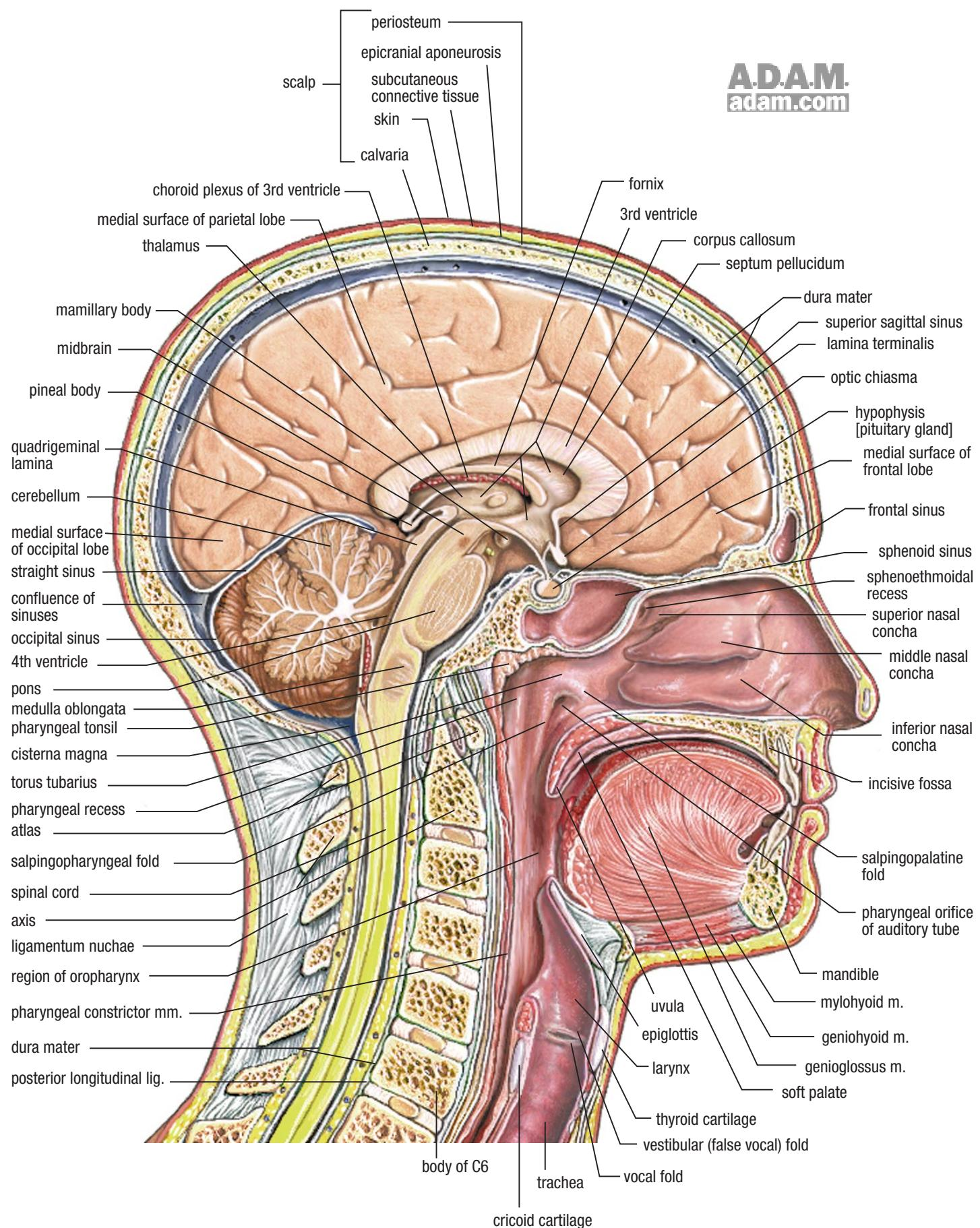

Plate 7: BRAIN, LATERAL VIEW



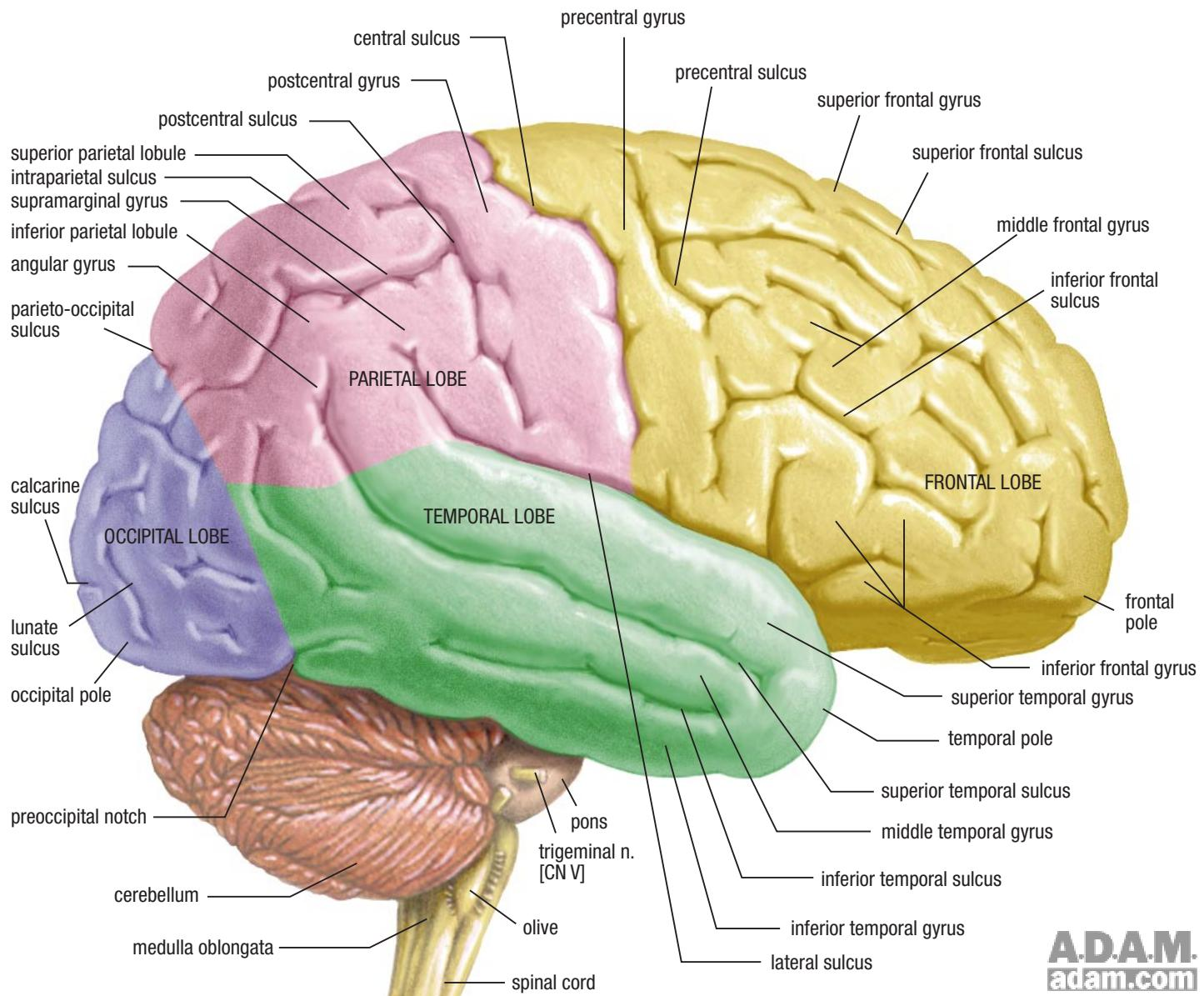

A.D.A.M.
adam.com

Return to: **Image Gallery**
 Image List

To enlarge, click on image.
Click on image again to return to original size.

Plate 8: SKELETON, LATERAL VIEW

ADAM.
adam.com

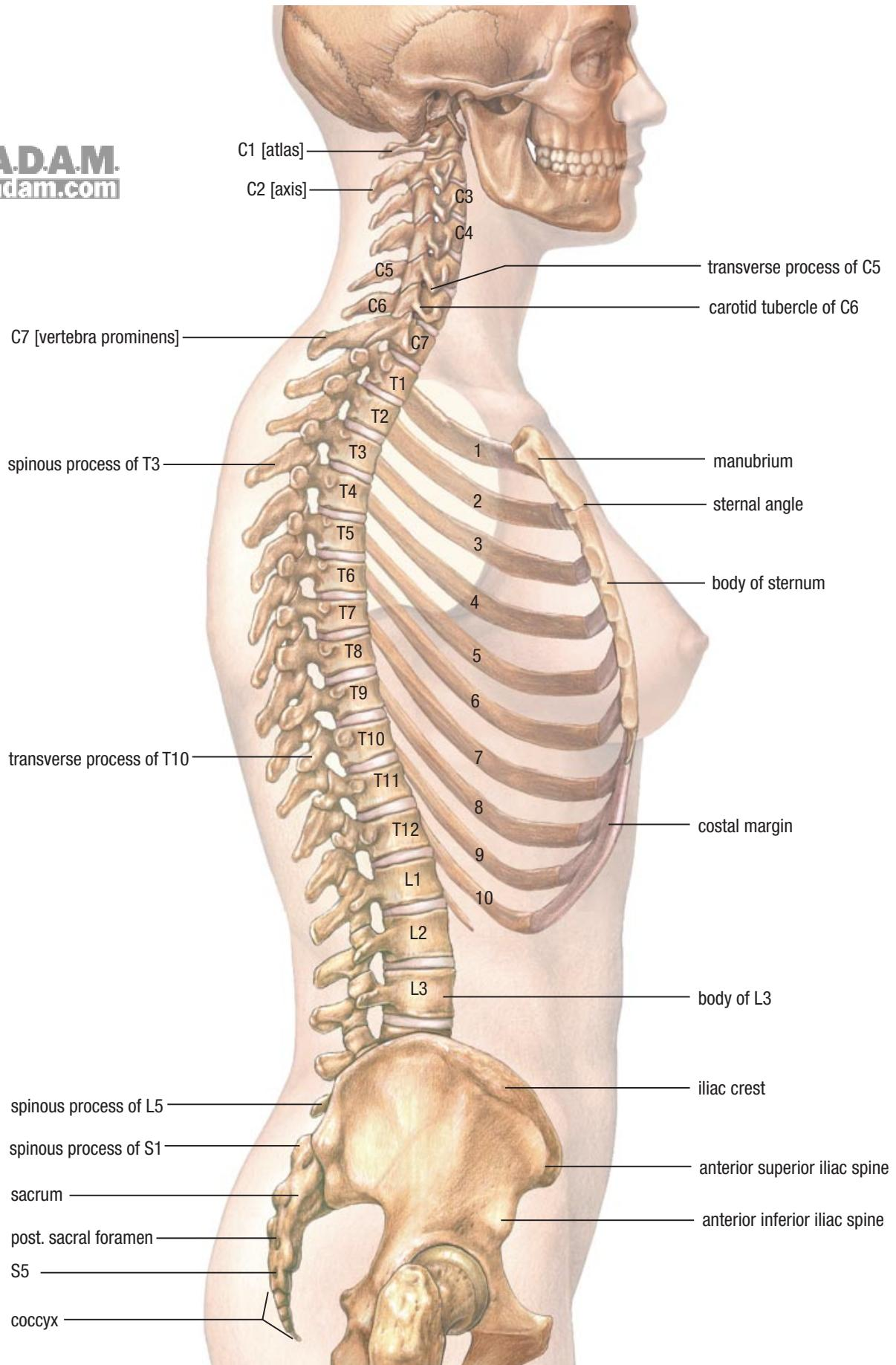

Plate 9: SKELETON, ANTERIOR VIEW



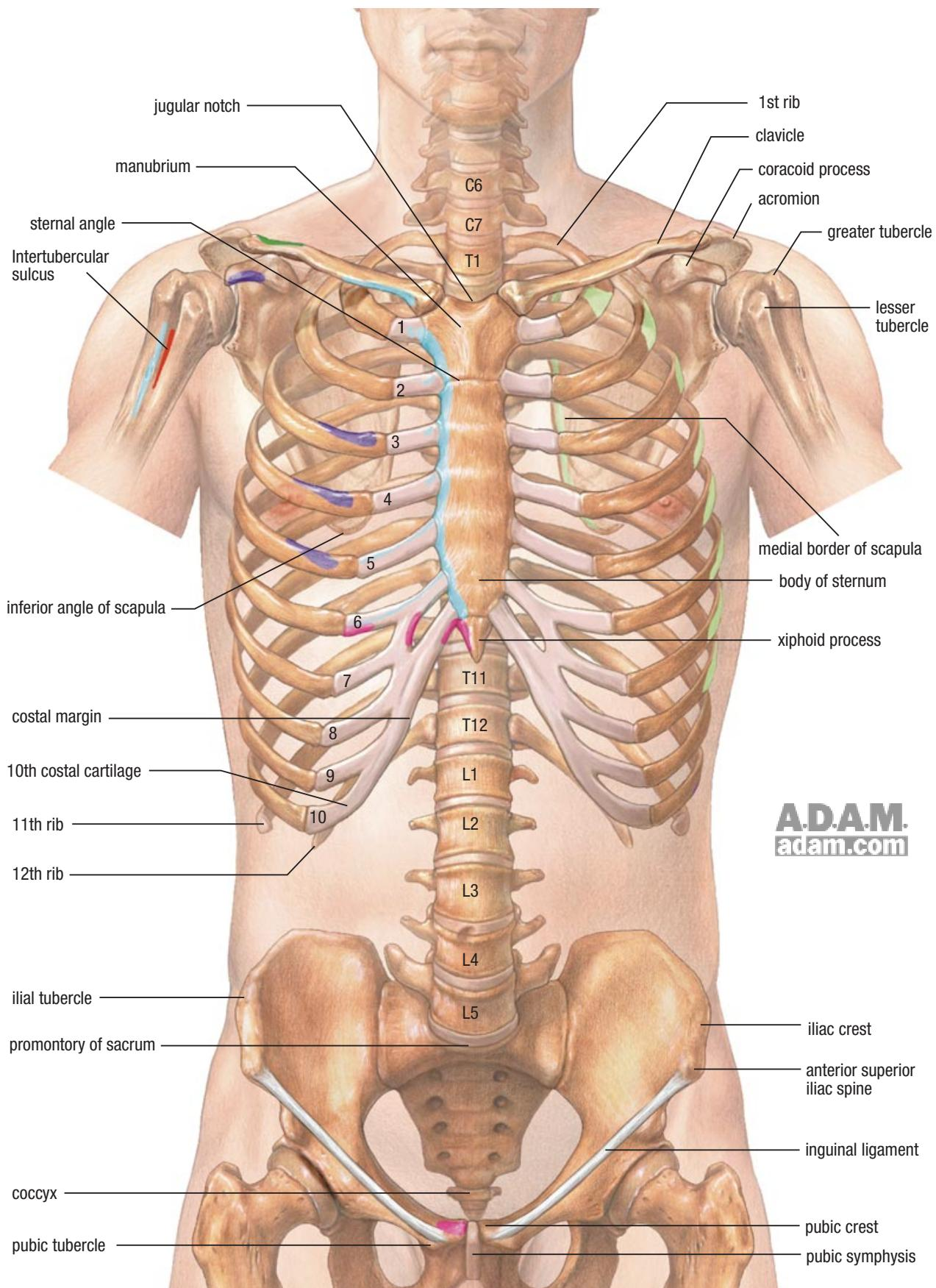

A.D.A.M.
adam.com

Plate 10: ARTERIES OF THORAX AND ABDOMEN, ANTERIOR VIEW

A.D.A.M.
adam.com

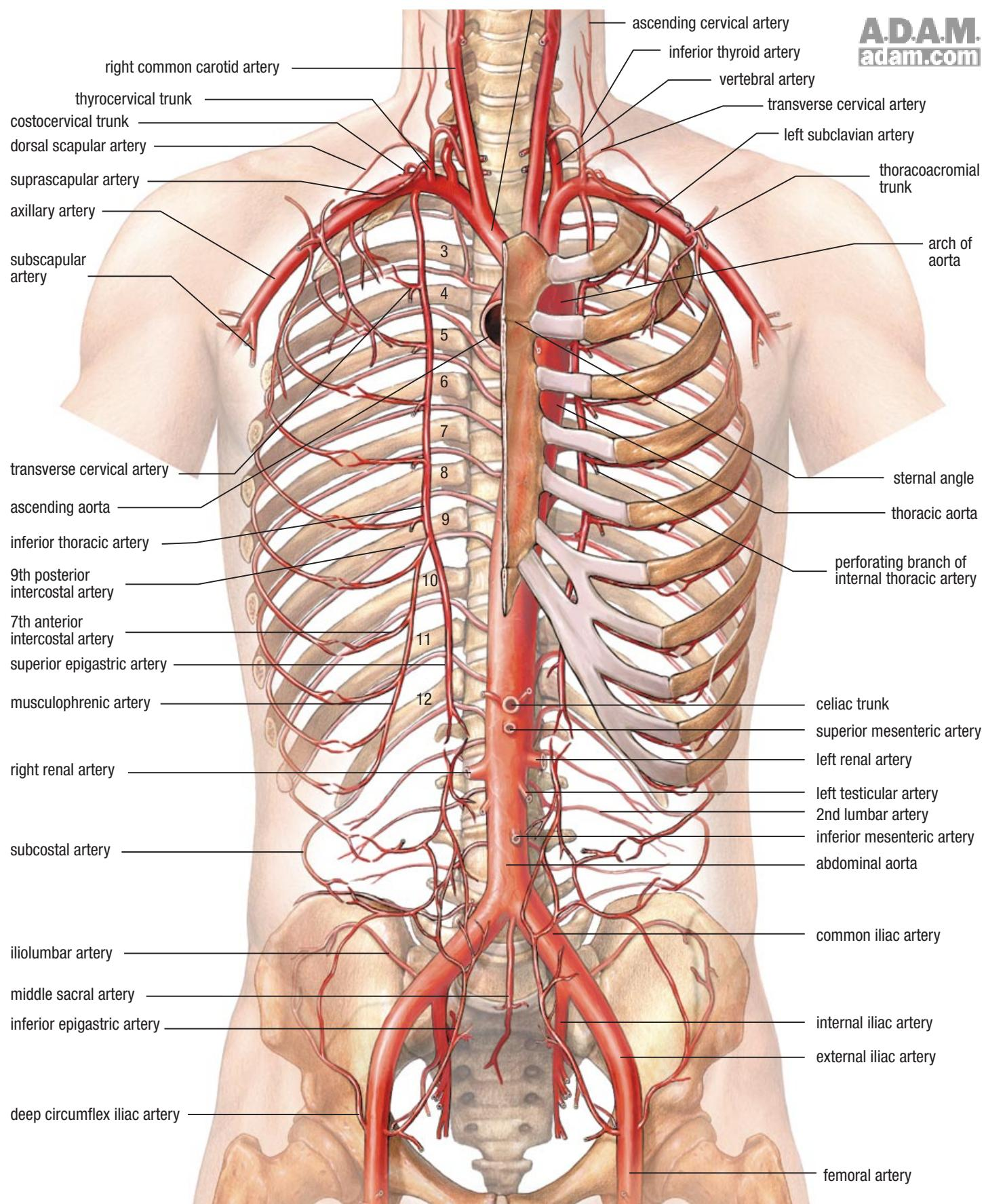

Plate 11: AUSCULTATION POINTS

A.D.A.M.
adam.com



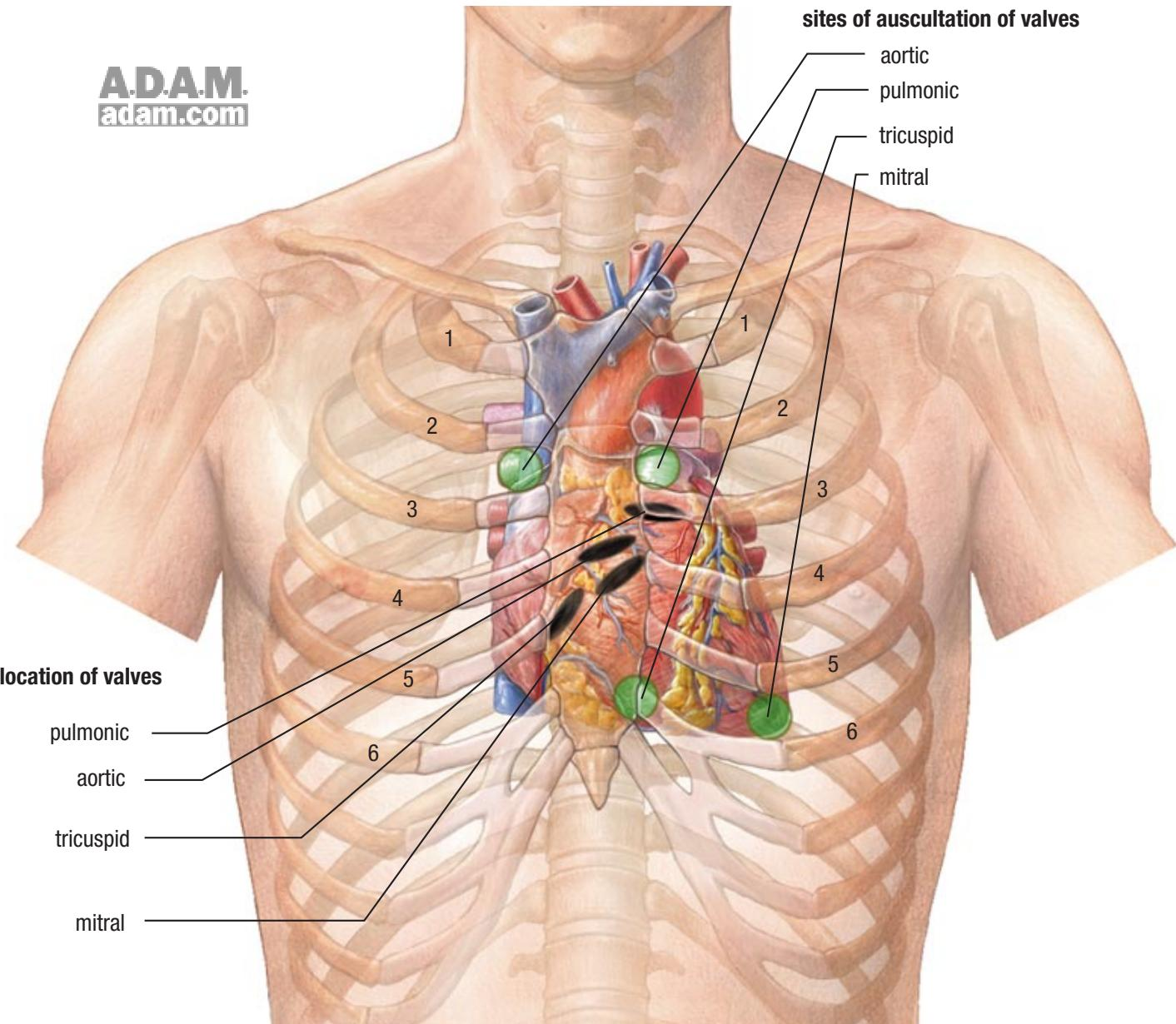

Return to: [Image Gallery](#)
 [Image List](#)

To enlarge, click on image.
Click on image again to return to original size.

Plate 12: MUSCULATURE OF THORAX AND ABDOMEN, ANTERIOR VIEW

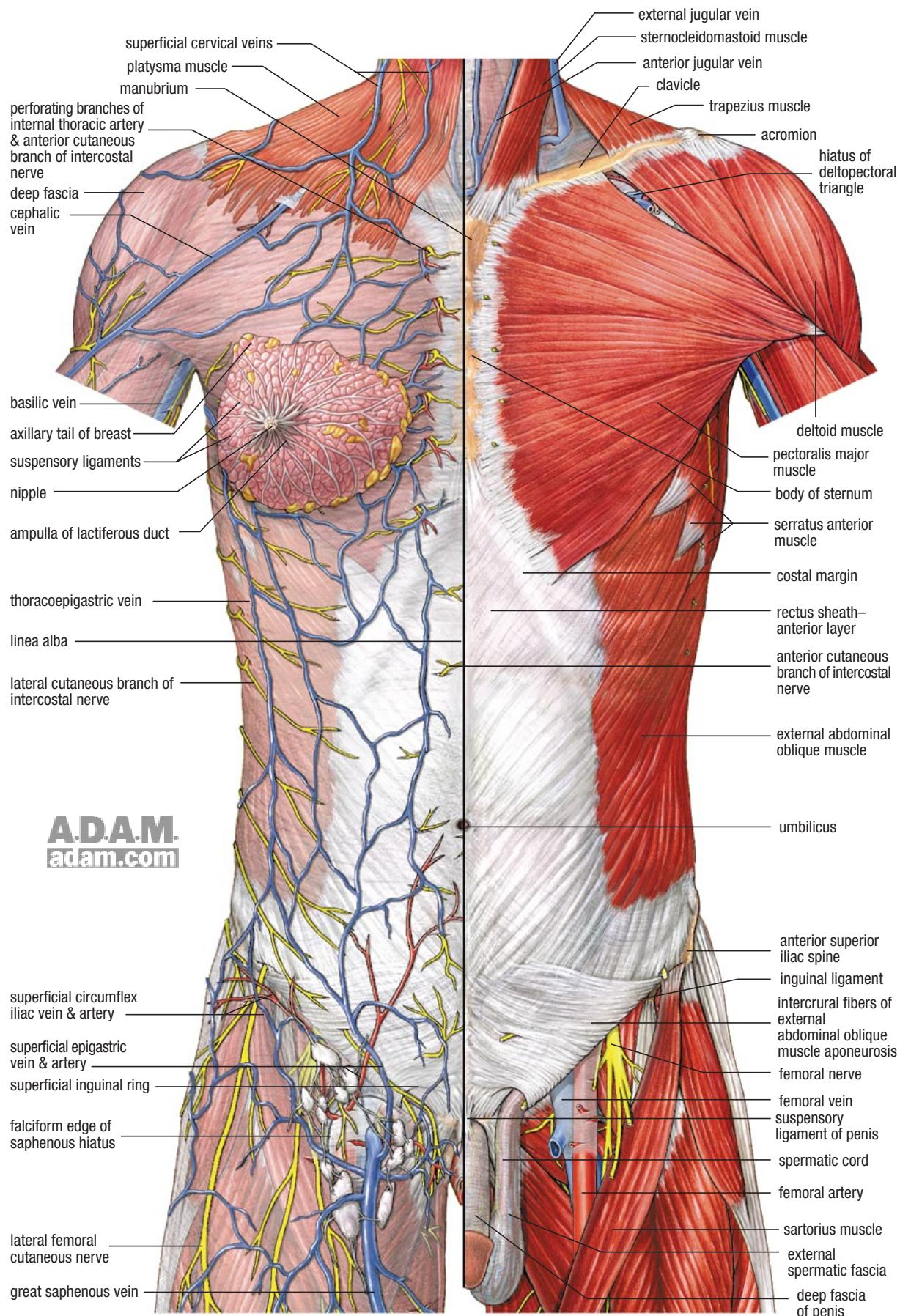

Plate 13: SKELETON, POSTERIOR VIEW

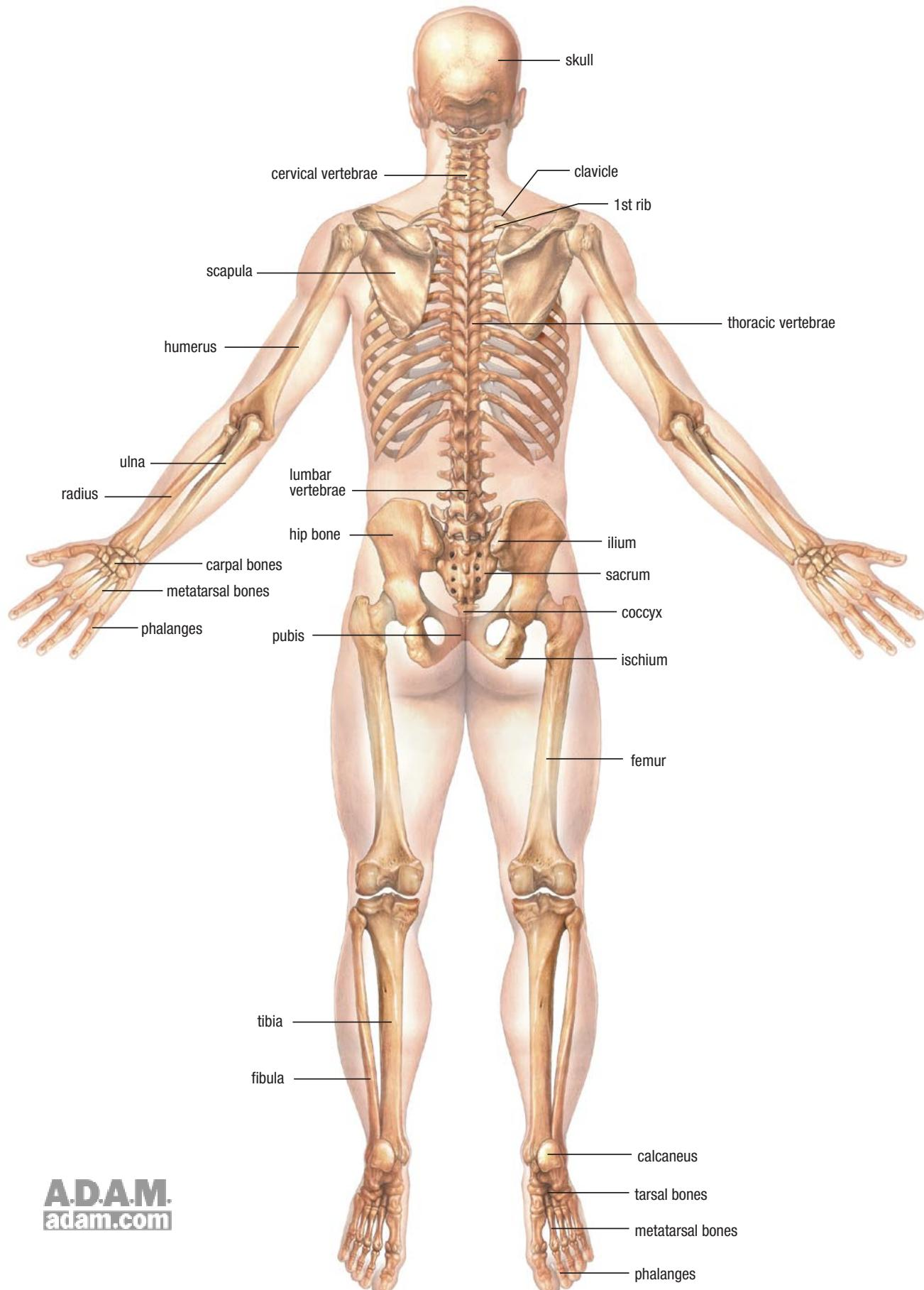

ADAM.
adam.com

Return to: **Image Gallery**
 Image List

To enlarge, click on image.
Click on image again to return to original size.

Plate 14: MUSCULATURE OF BACK, POSTERIOR VIEW



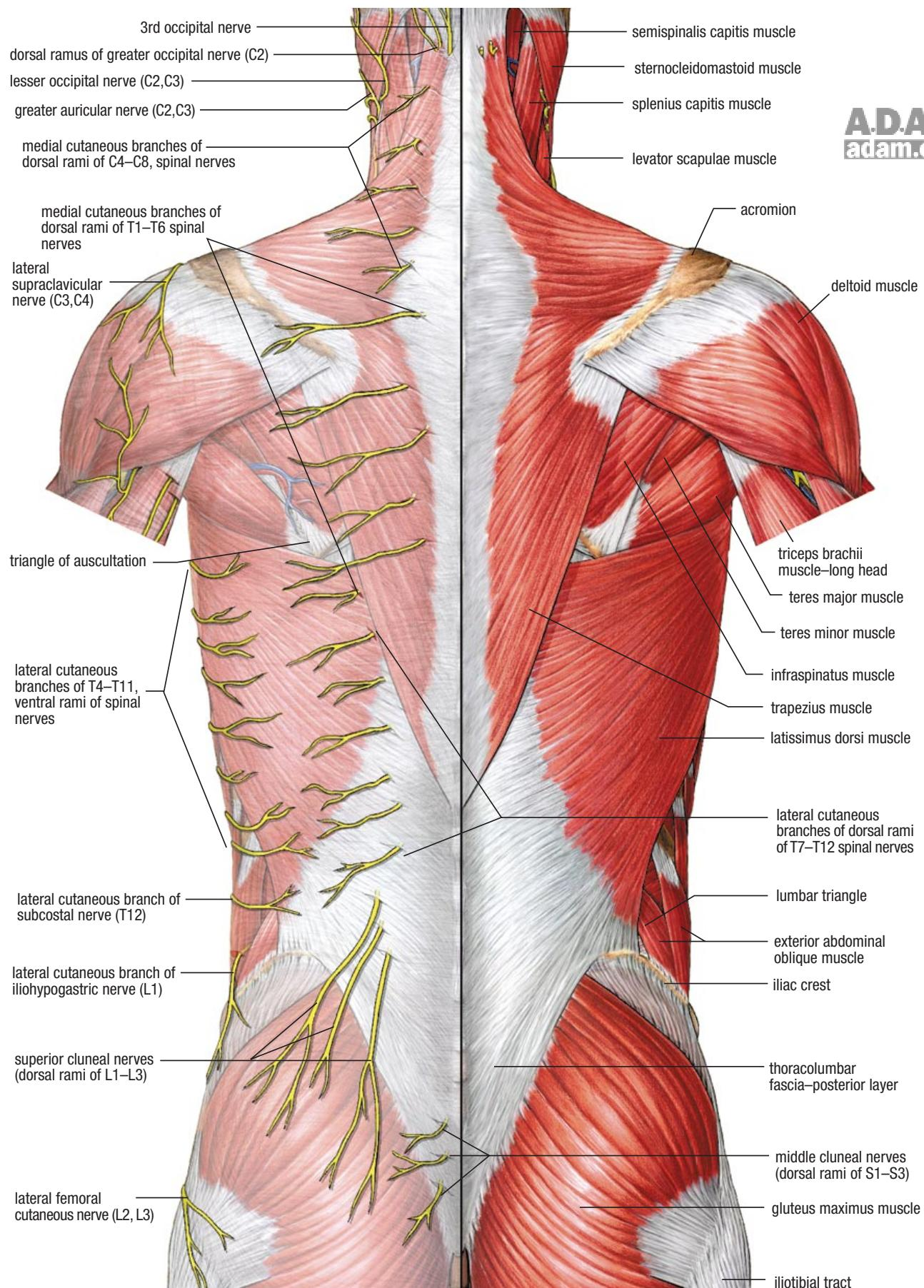

A.D.A.M.
adam.com

Plate 15: SKELETON OF UPPER LIMB, ANTERIOR VIEW



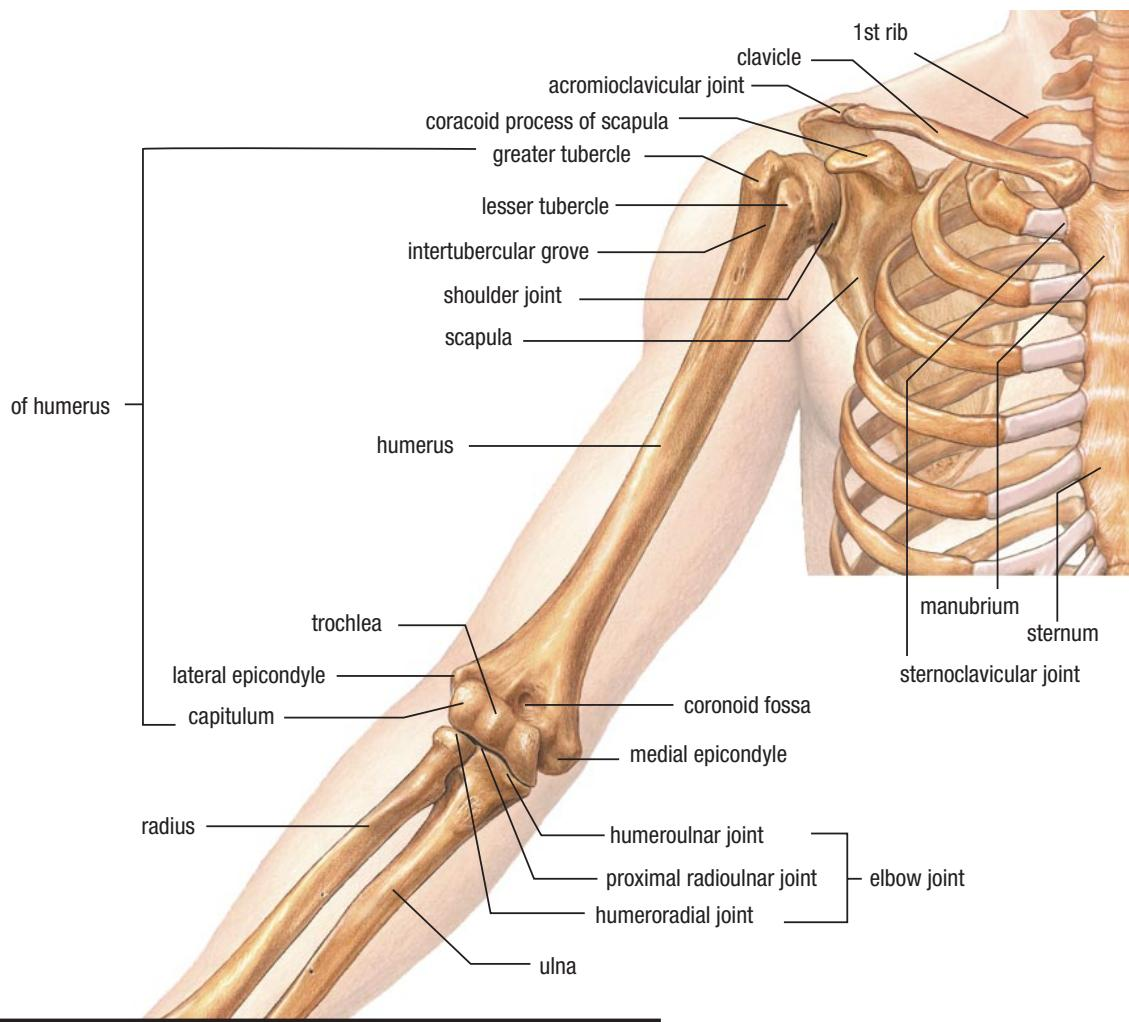

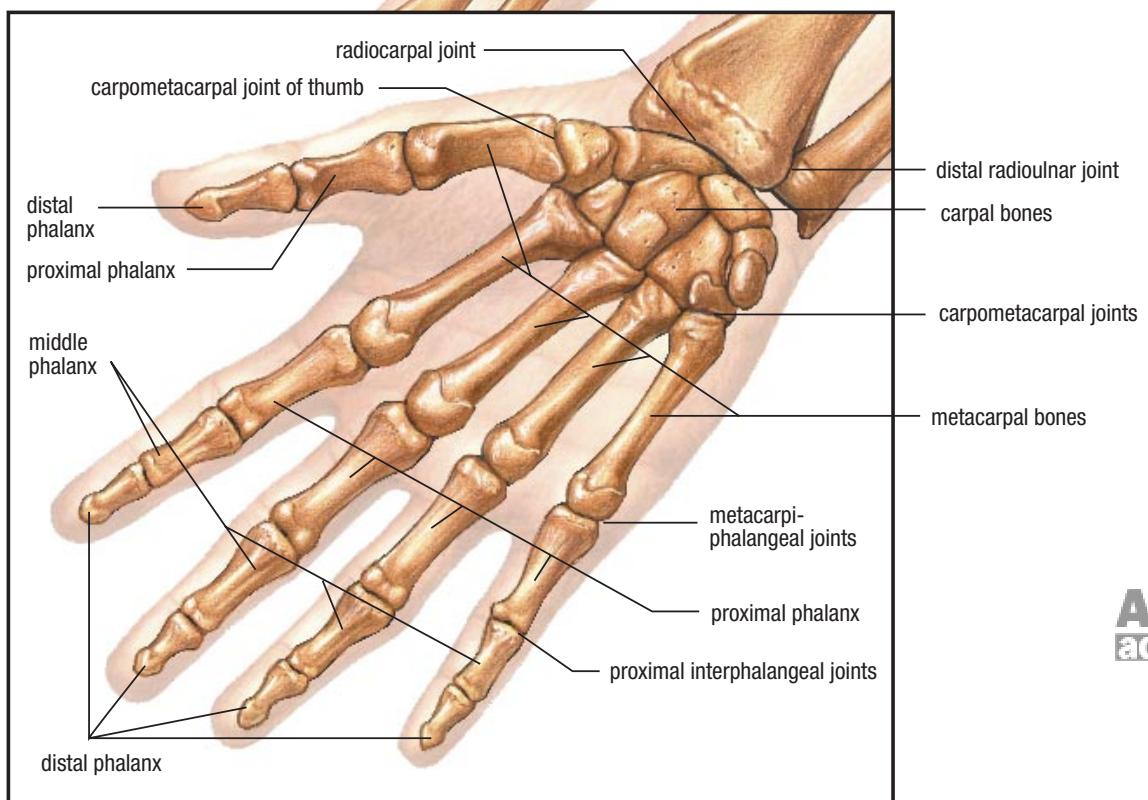

A.D.A.M.
adam.com

Plate 16: ARTERIES OF UPPER LIMB, ANTERIOR VIEW

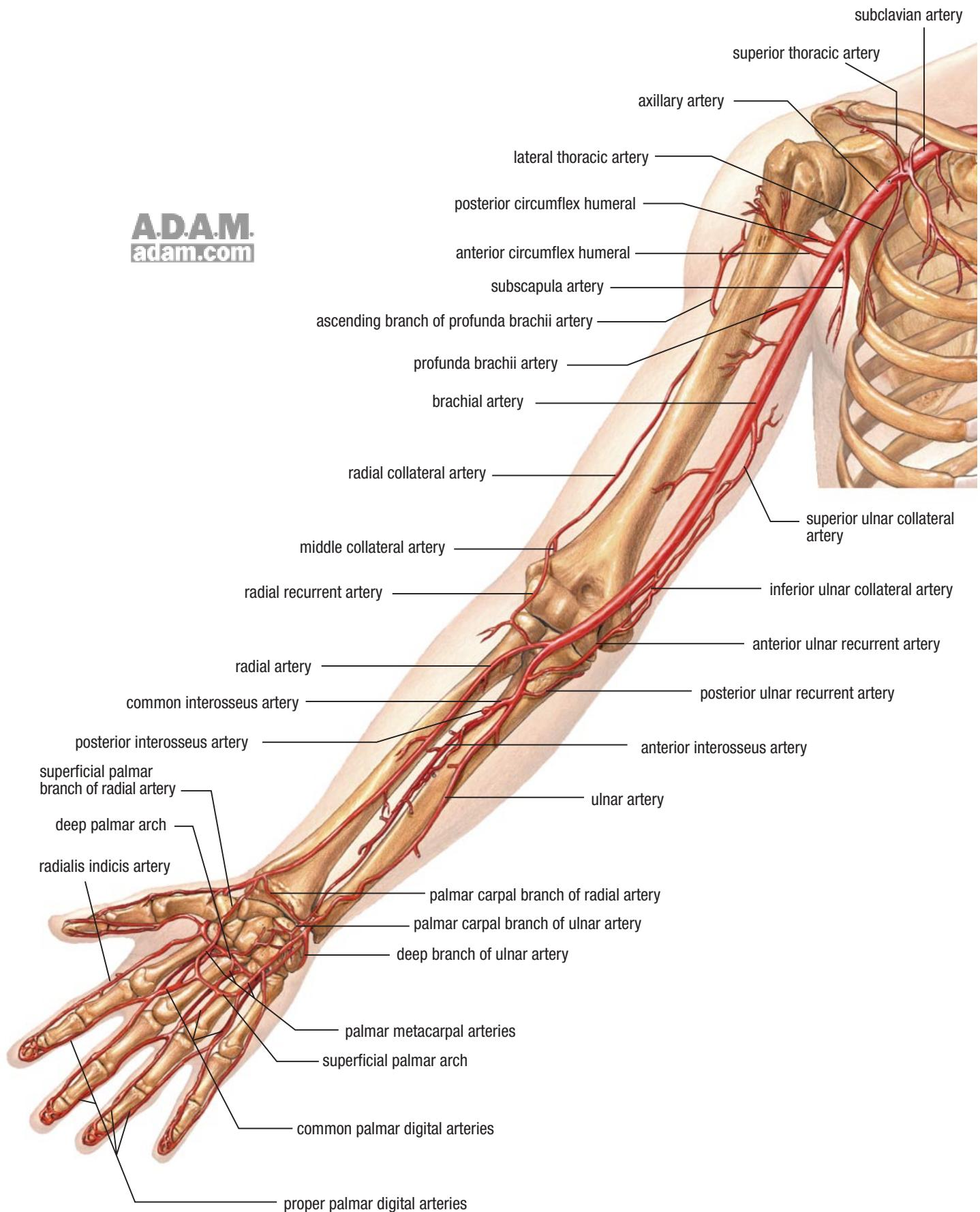

Plate 17: NERVES OF UPPER LIMB, ANTERIOR VIEW



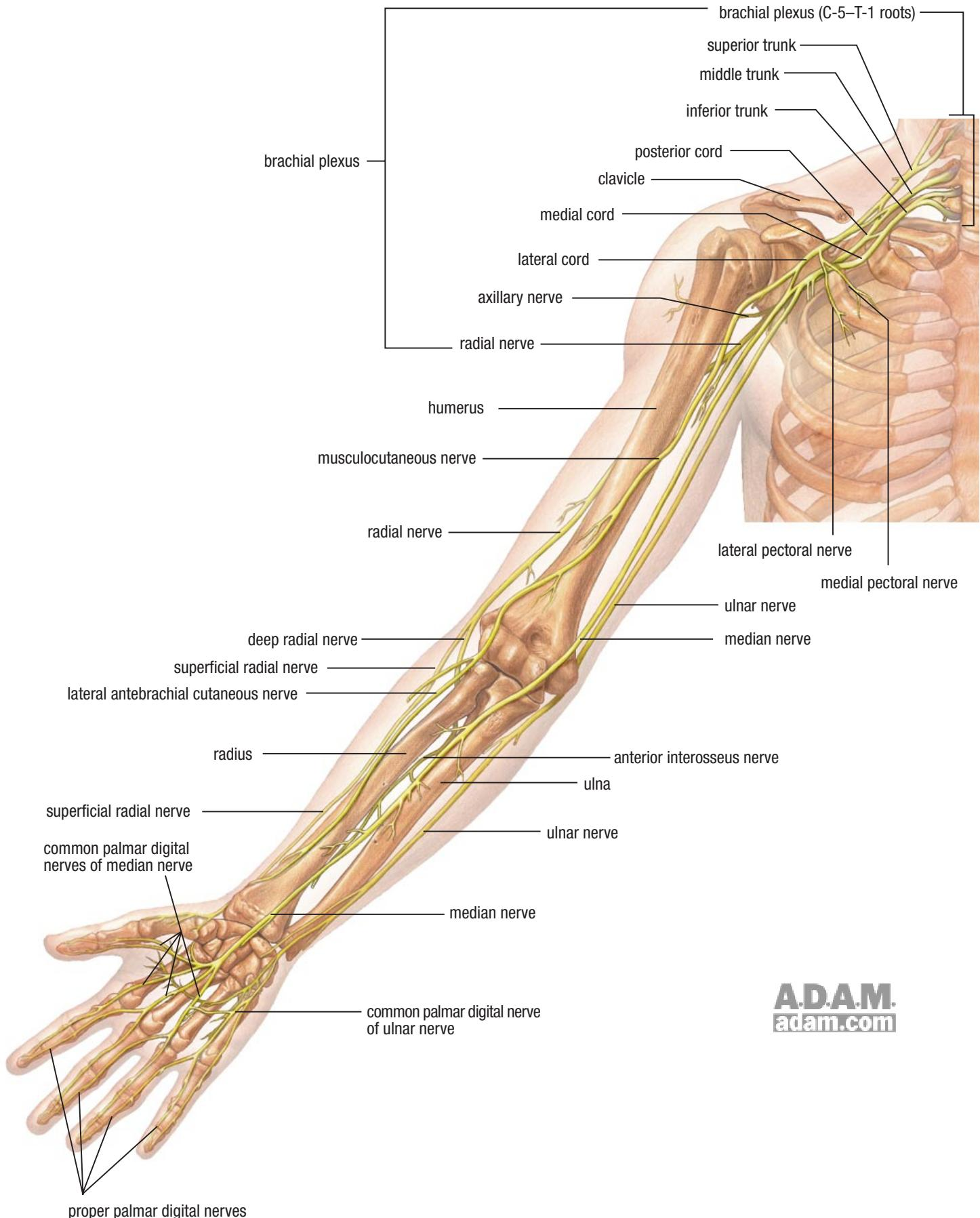

A.D.A.M.
adams.com

Plate 18: MUSCULATURE OF THORAX AND UPPER LIMB, LATERAL VIEW

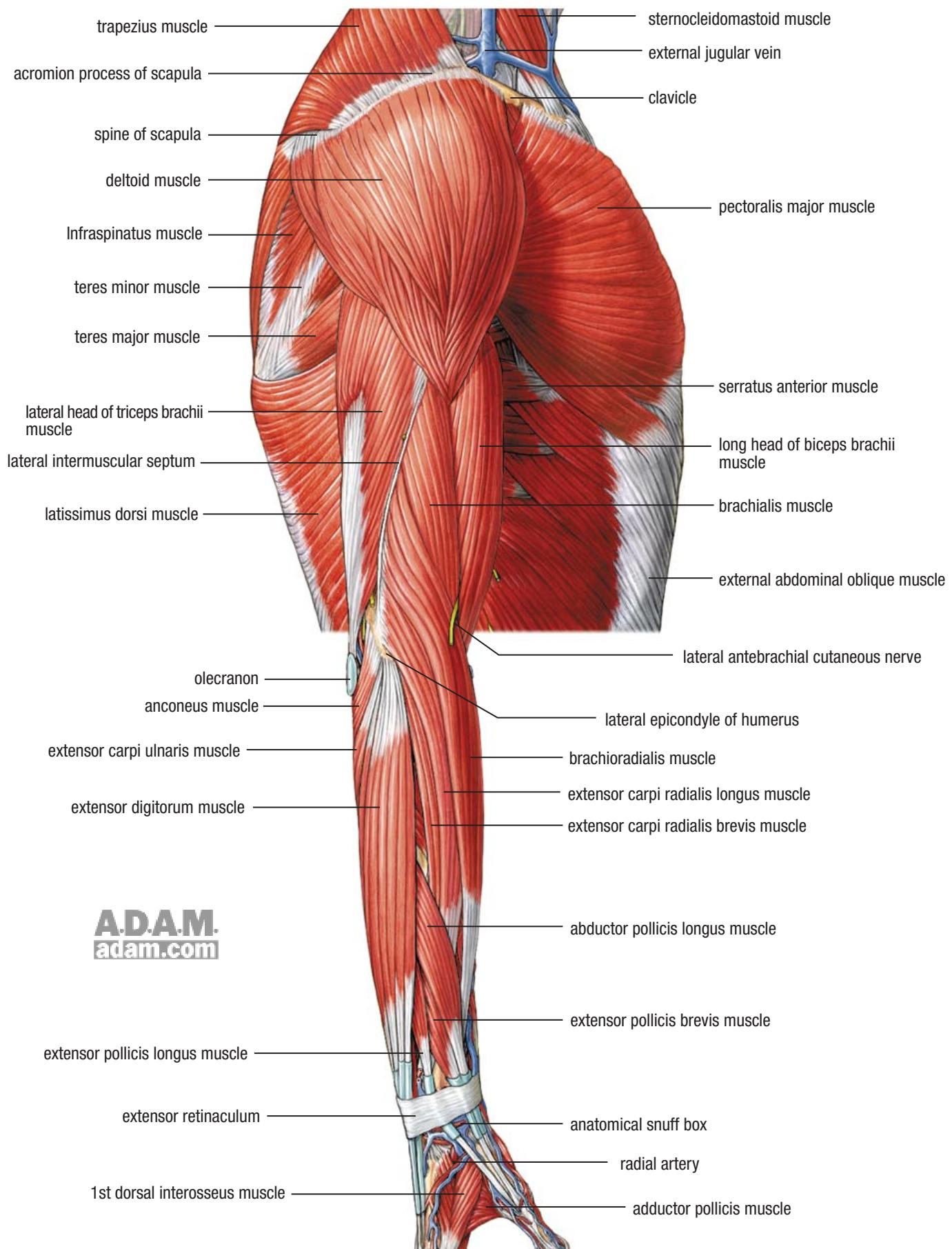

Plate 19: SKELETON OF LOWER LIMB, ANTERIOR VIEW

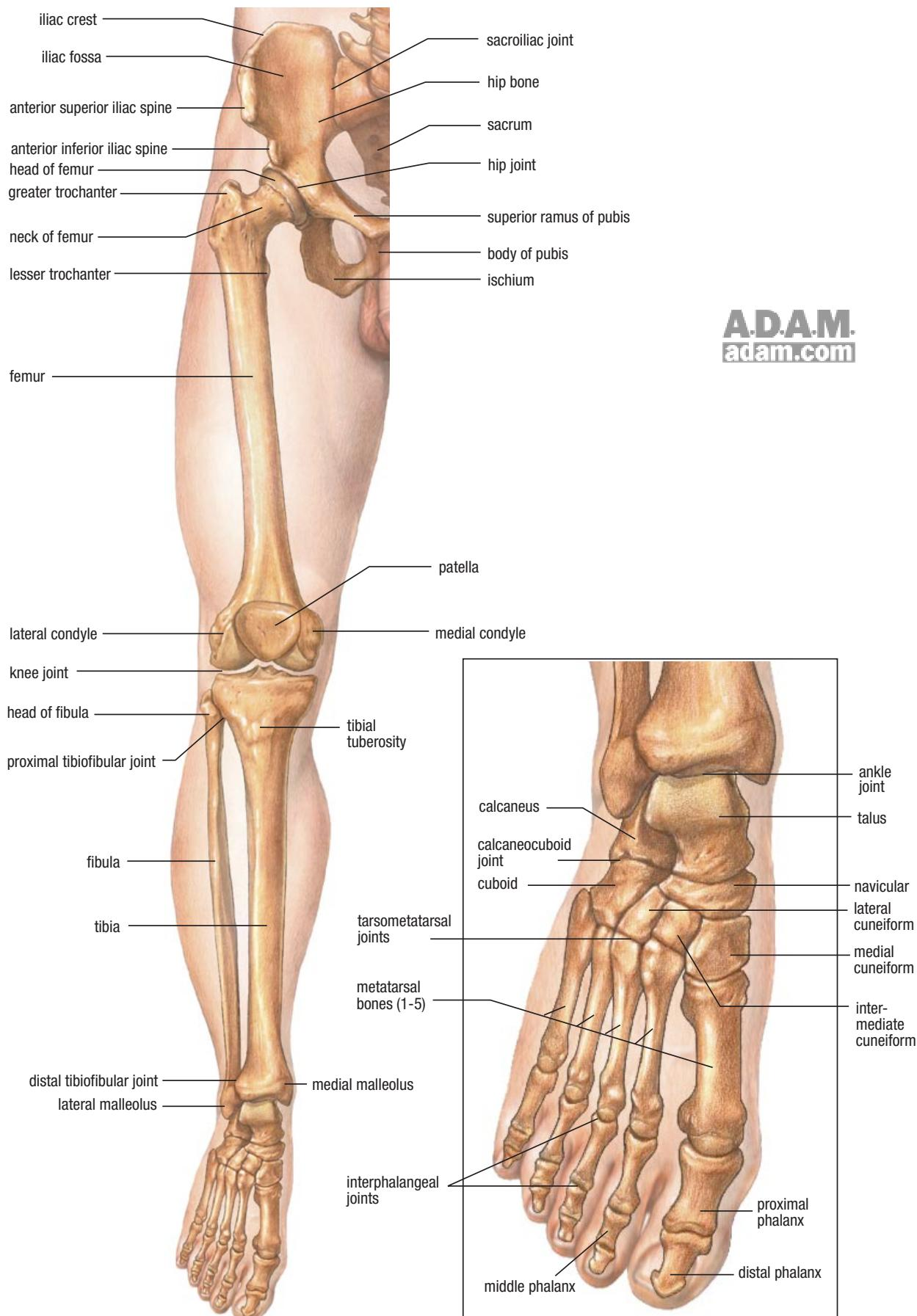

Plate 20: ARTERIES OF LOWER LIMB, ANTERIOR AND POSTERIOR VIEWS



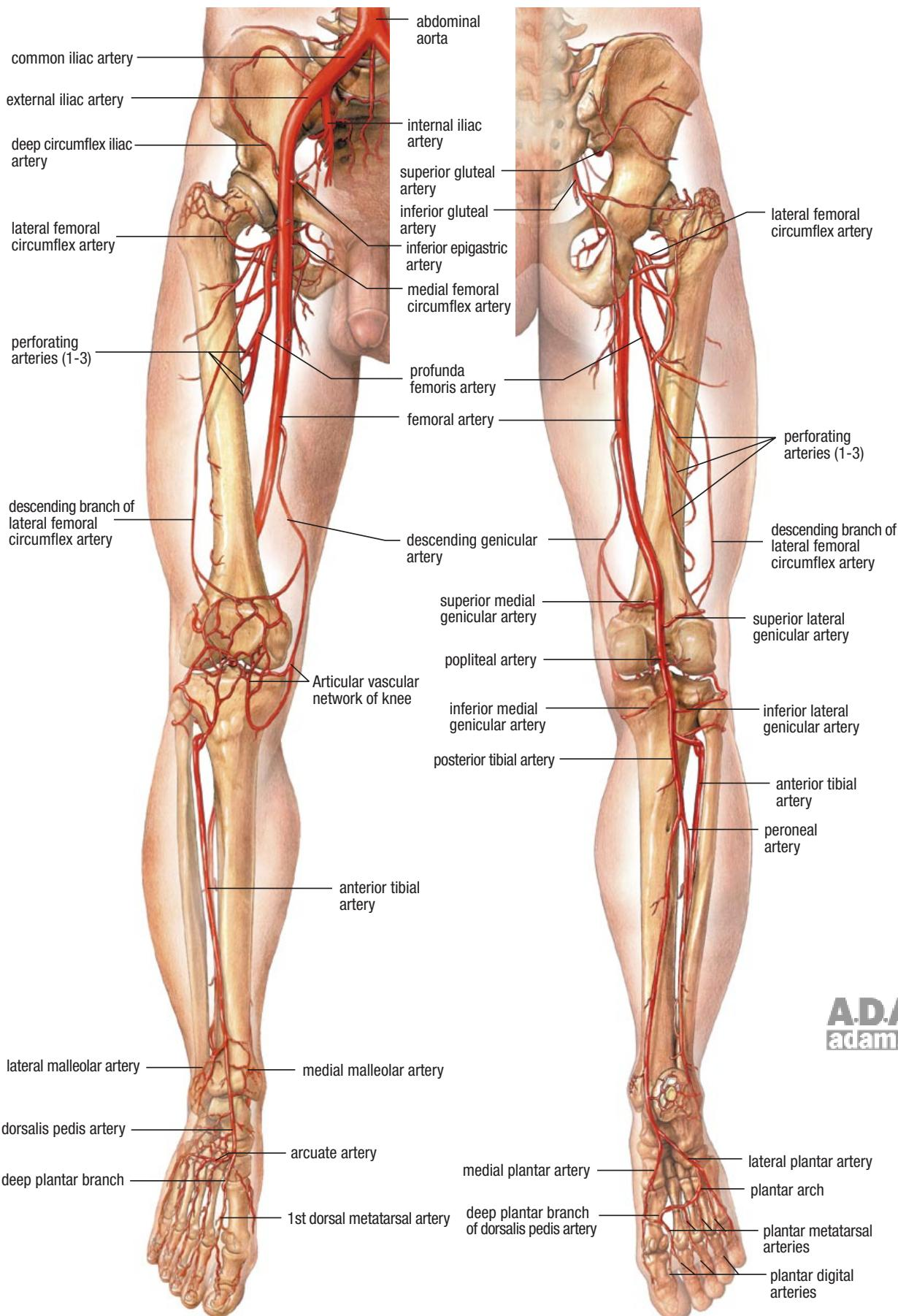

ADAM
adam.com

Plate 21: NERVES OF LOWER LIMB, ANTERIOR AND POSTERIOR VIEWS

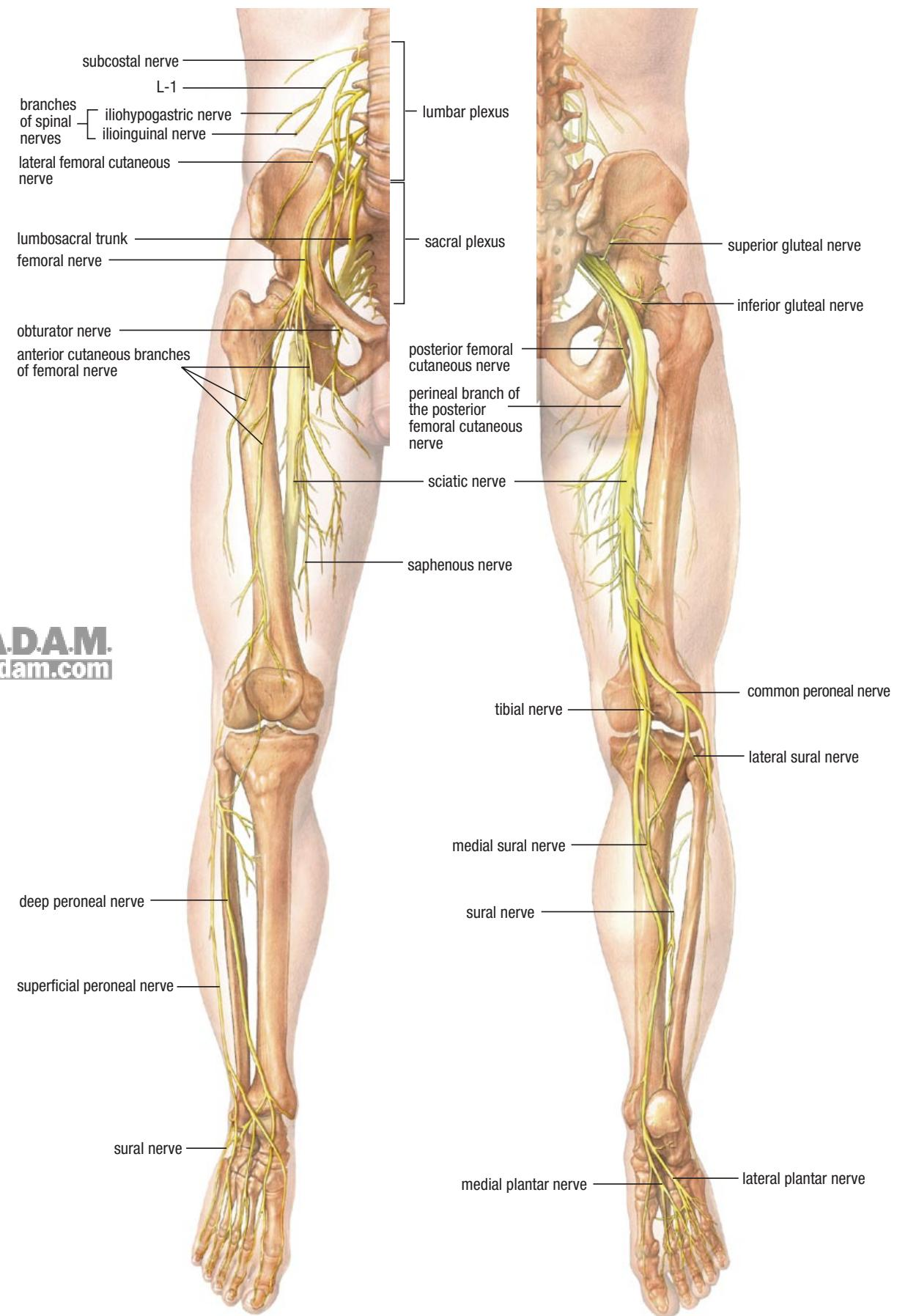

Plate 22: MUSCULATURE OF LOWER LIMB, LATERAL AND MEDIAL VIEWS



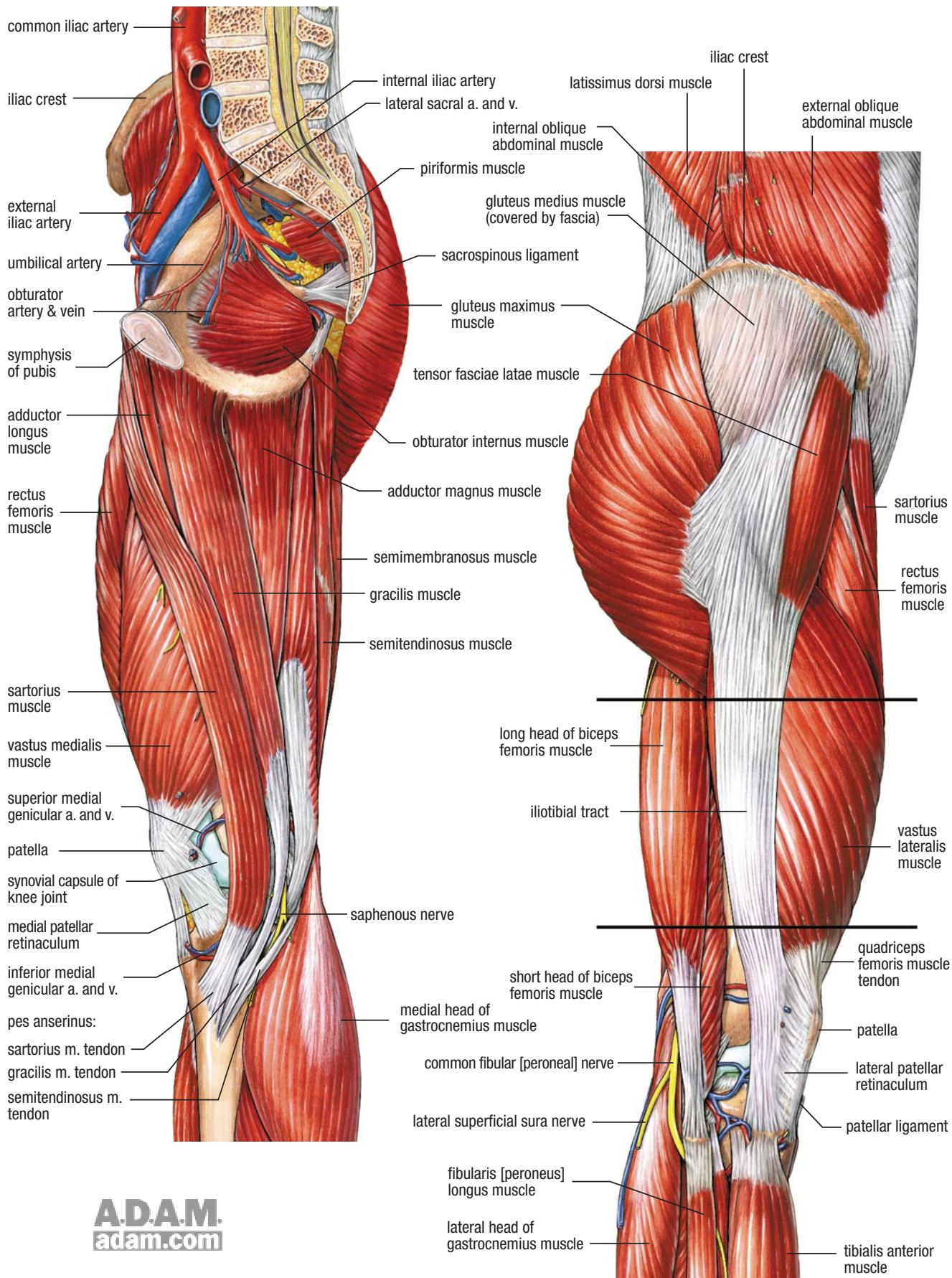

A.D.A.M.
adam.com

Return to: [Image Gallery](#)
[Image List](#)

To enlarge, click on image.
[Click on image again to return to original size.](#)

Plate 23: RESPIRATORY SYSTEM, ANTERIOR VIEW

A.D.A.M.
adam.com

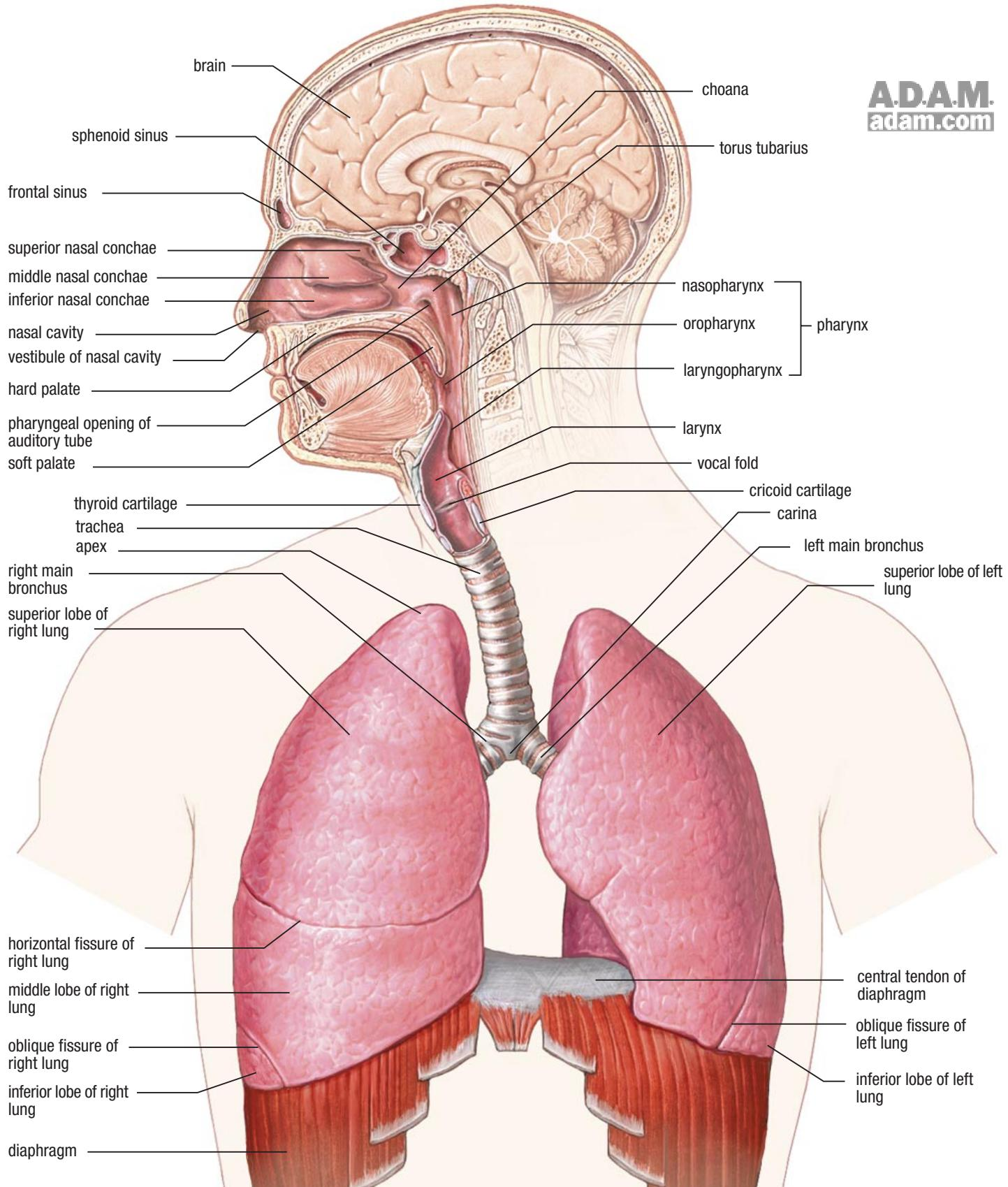

Plate 24: DIGESTIVE SYSTEM, ANTERIOR VIEW

A.D.A.M.
adam.com

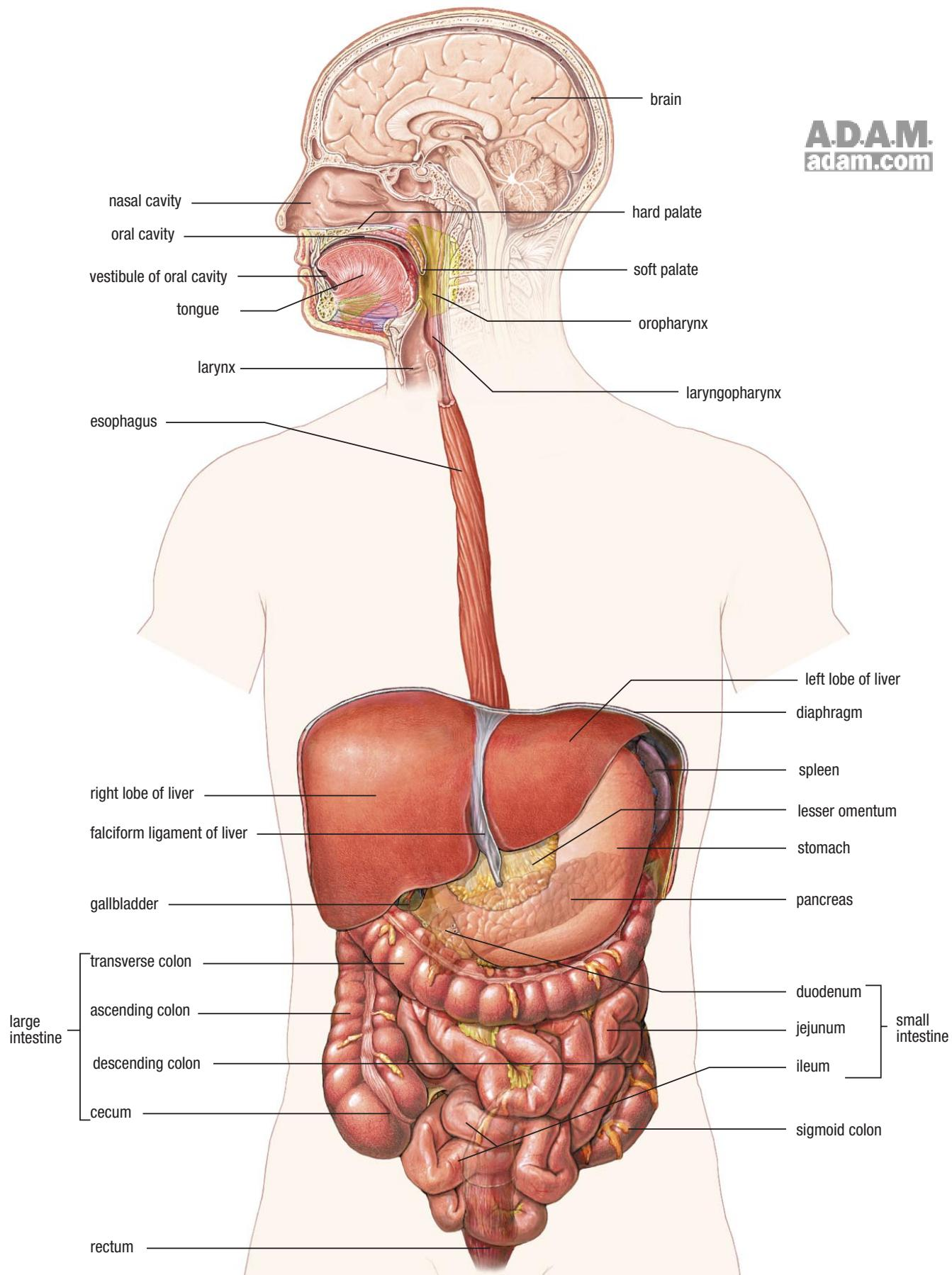

Plate 25: LYMPHATIC SYSTEM, ANTERIOR VIEW

A.D.A.M.
adam.com

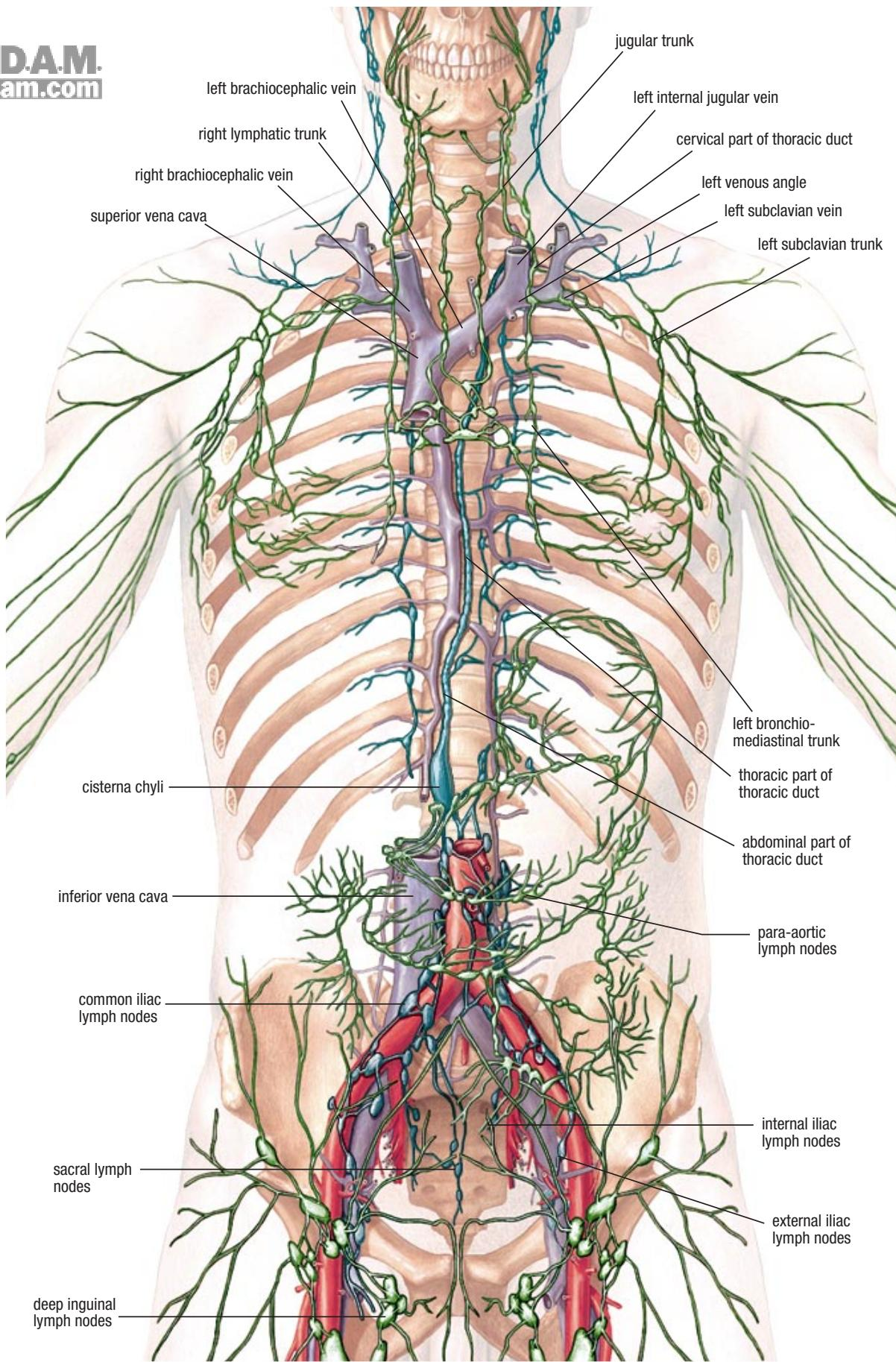

Plate 26: MALE AND FEMALE UROGENITAL SYSTEMS, MIDSAGITTAL VIEW

A.D.A.M.
adam.com



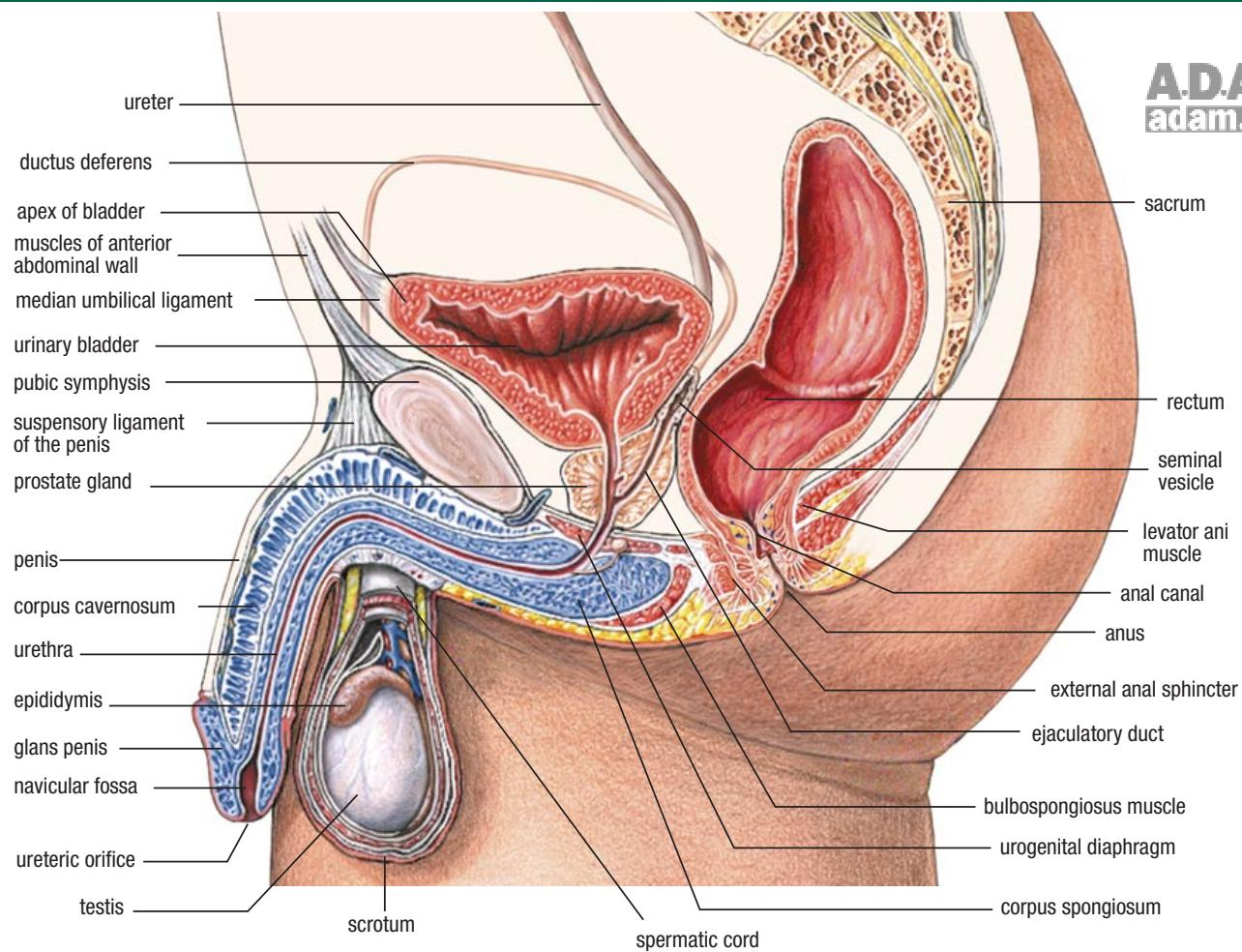

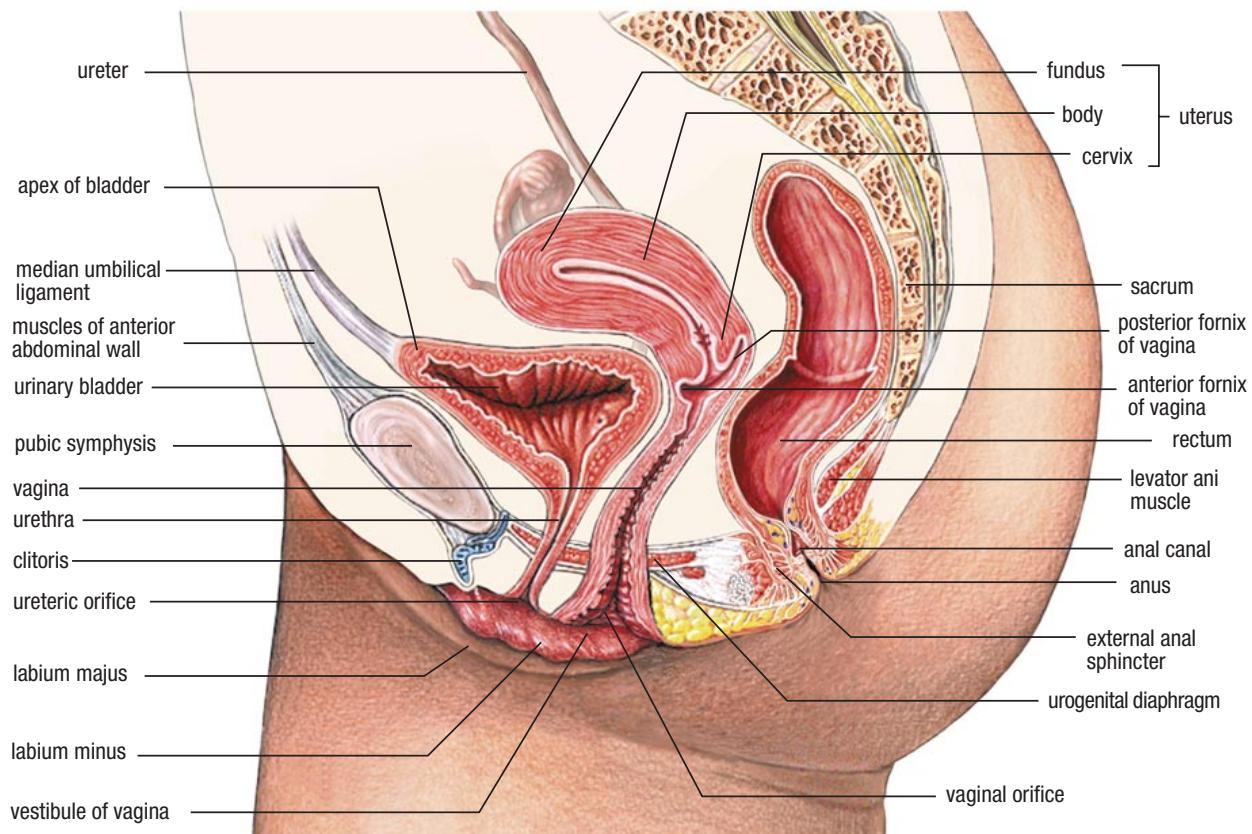

To navigate from the menu bar:

Clicking on:



Displays first page of document



Displays previous page



Displays next page



Displays last page of document



Displays previous page view



Returns from previous page view

Additional Menu Bar Buttons



Scrolls through window



Sets page view to 100%



Magnifies page view



Displays whole page



Reduces page view



Scales page to window width



Closes thumbnail and bookmark areas



Finds text



Displays bookmarks



Displays thumbnails



RETURN TO TABLE
OF CONTENTS



HOW TO NAVIGATE
FROM THE SCREEN

To navigate from the screen:

- Click on labeled arrows or buttons.
- Click on linked type to go to linked page. Which type is linked will be explained on each page.

- If cursor changes to:



Click to start reading



Click to continue



Shift-click to read backwards



Click to exit



RETURN TO TABLE
OF CONTENTS



HOW TO NAVIGATE
FROM THE MENU BAR